

REVIEW

View Article Online

View Journal | View Issue

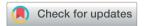

Cite this: RSC Adv., 2018, 8, 28095

Skin cancer detection using non-invasive techniques

Vigneswaran Narayanamurthy, (1)\*\*ab P. Padmapriya, A. Noorasafrin, B. Pooja, K. Hema, Al'aina Yuhainis Firus Khan, K. Nithyakalyani and Fahmi Samsuri

Skin cancer is the most common form of cancer and is globally rising. Historically, the diagnosis of skin cancers has depended on various conventional techniques which are of an invasive manner. A variety of commercial diagnostic tools and auxiliary techniques are available to detect skin cancer. This article explains in detail the principles and approaches involved for non-invasive skin cancer diagnostic methods such as photography, dermoscopy, sonography, confocal microscopy, Raman spectroscopy, fluorescence spectroscopy, terahertz spectroscopy, optical coherence tomography, the multispectral imaging technique, thermography, electrical bio-impedance, tape stripping and computer-aided analysis. The characteristics of an ideal screening test are outlined, and the authors pose several points for clinicians and scientists to consider in the evaluation of current and future studies of skin cancer detection and diagnosis. This comprehensive review critically analyses the literature associated with the field and summarises the recent updates along with their merits and demerits.

Received 16th May 2018 Accepted 22nd July 2018

DOI: 10.1039/c8ra04164d

rsc.li/rsc-advances

## Introduction

Skin cancer is a common type of cancer that emerges from the skin. It is extended due to the development of abnormal growth of cells. These cells can invade other parts of the body. More than 90% of cases occur due to the exposure of UV radiation. The UV radiation wavelength ranges from 100 nm to 400 nm. Cancer occurs due to unrepaired DNA damage to skin cells which is caused mostly due to UV radiation. In melanoma, cancer cells arise from moles on the skin which causes inflammation around the epidermal layer which in turn increases the temperature around it.<sup>1</sup>

A survey in 2015 found about 17.5 million cancer cases worldwide and 8.7 million deaths occurred due to cancer. As part of the epidemiological transition, cancer incidence is expected to increase in the future, considering limited health care resources. Past statistics and trends are shown in Fig. 1. In 2017, out of 5.4 million cases of non-melanoma skin cancer, only 3.3 million people were treated in the US. Over 87 110 new cases of melanoma will be diagnosed in the US, but estimation found that 9730 people will die of melanoma due to lack of healthcare resources. About 2 to 4% cases of people are suffering from

## Classifications of skin cancer

Skin cancer is categorized into three types which are basal cell skin cancer, squamous skin cancer and malignant skin cancer. The first two skin cancers are grouped together as non-melanoma skin cancers. The stages of skin cancer is shown in Fig. 1.<sup>4</sup> The features and the treatment involved in each type of cancers are discussed below.

#### Basal cell skin cancer

Basal cancer cell (BCC) is the least aggressive of non-melanoma skin cancer derived from keratinocytes that resemble epidermal basal cells.<sup>5</sup> BCC appears like a flesh coloured pearl likes a bump or a pinkish patch of skin. BCC is due to skin exposure especially found in the sun exposed areas such as the face, head, neck, arms,

melanoma skin cancer in India.¹ In a report published ten years ago, skin cancer ranked 10th as the most common cancer in Malaysia and accounted for 2.6% of all cancer cases in the country. Melanoma is not very prevalent in Malaysia and occurred in only 5.4% of the patients who attended the dermatology clinic in Hospital Kuala Lumpur, but awareness among them is very less.² At present, between two and three million non-melanoma skin cancers and 132 000 melanoma skin cancers happen globally every year. According to the recent research on skin cancer trends in Asia, it was found that skin cancer rates among the fairer-skinned were approximately three times higher than those who generally have darker complexions. Prevalence rates of skin cancer in Singapore increased from 1968 to 2006, especially among older Chinese.³

<sup>°</sup>InnoFuTech, No: 42/12, 7th Street, Vallalar Nagar, Pattabiram, Chennai, Tamil Nadu 600072, India. E-mail: PEL13006@stdmail.ump.edu.my

<sup>&</sup>lt;sup>b</sup>Faculty of Electrical and Electronics Engineering, University Malaysia Pahang, Pekan 26600, Malaysia

Department of Biomedical Engineering, Veltech Multitech Dr. RR & Dr. SR Engineering College, Chennai 600 062, India

<sup>&</sup>lt;sup>d</sup>Department of Biomedical Science, Faculty of Allied Health Sciences, International Islamic University Malaysia, 25200 Kuantan, Pahang, Malaysia

RSC Advances Review

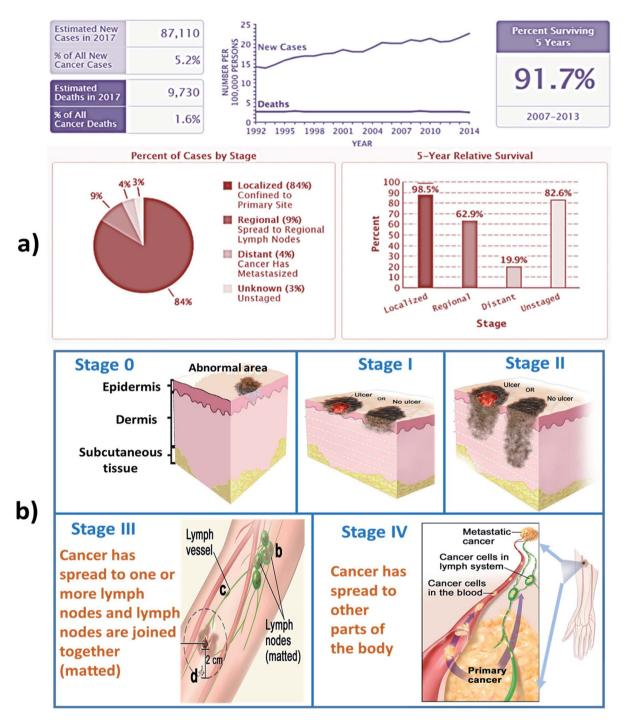

Fig. 1 shows (a) recent stats and (b) stages of skin cancer. (Data Source: NCI SEER Cancer Stat Facts).<sup>7</sup>

legs, and abdomen. BCC can spread over the body and grows in nerves and bones. BCC is often known as non-melanoma cancer.<sup>6</sup> BCC occurs in at least 2–3 millions of people per year. BCC has low death rate. It can be cured by simple treatment like radiation therapy and tropical medications such as fluorouracil.

#### Squamous cell carcinoma

Squamous cancer cell (SCC) is the cancer of keratinocyte cells found on the outer surface of the skin. It appears like a red firm

bumps scaly patches. It is caused due to over sun exposure. It is more commonly found in people who have pale light skin. It is mainly found in the regions like ear, face, neck, chest, and back. More than 1 million of people were affected due to SCC and 80 000 people died. In past three decades, there is huge increase in SCC among the US. The death rate of SCC is higher than BCC but comparatively lower than melanoma. BCC and SCC carry the ultraviolet radiation and damage the DNA directly. SCC results in ulceration and ends up with bleeding disorders. It

should be treated at the earlier stage else it will grow in the dense amount in the body. SCC is characterized by proliferation of invasive squamous cells which are able to invade other tissues. It can be treated by photodynamic therapy, tropical chemotherapy, and curettage and electrodessication. SCC is the second common cancer in the world. It is not dangerous than that of melanoma. 4.8

#### Malignant melanoma

Melanoma arises from melanocytes, specialized pigmented cells that are found abundantly in basal layer of epidermis.9 Malignant melanoma consist of four major histological subtypes frequently reported namely superficial spreading melanoma (70%), nodular melanoma (15%), lentigo maligna melanoma (13%), and acral lentiginous melanoma (2-3%).10 Melanoma is usually observed as a dark spot on the epidermal (outer) layer of the skin. It is the fast-growing cancer cells that have the ability to spread over the surrounding tissue of the body. The malignant melanoma is caused due to UV radiation and damages the DNA indirectly. The free radical and the reactive oxygen species are the two leading causes of DNA damage. Research indicates that intentness of sunscreen components into the skin, conjugate with 60 min exposure to UV leads to the increase of free radical in the skin.8 Globally in 2012 malignant melanoma occurred among 232 000 people, and 55 000 people have died.11 Malignant melanoma is the deadliest cancer, but it can be cured at early stages of cancer. It is normally treated with chemotherapy, targeted therapy, and radiation therapy.

Detection of skin cancer in the early stage is useful in treating the condition very quickly. Detection systems pave the way for the diagnosis, but the result was not that precise comparing to biopsy test which is an invasive method. Along with the cost involved, the after-effects of biopsy include severe infectious problem around the punctured area. If the condition found to be more severe in the biopsy test, then surgery is performed, this adds to the cost along with the complexities. Other methods like radiotherapy, chemotherapy and drug therapy can be given, but the loss of hair and sittings often makes the patient to the worst condition. By taking into account all these points, many sensors are fabricated and designed to detect the skin cancer in a non-invasive manner, unlike biopsy. In this comprehensive review article, the recent non-invasive approaches involved in skin cancer detections are summarised.

# Literature search performed

The literature search was performed using Google Scholar. The search was carried out for the keywords "Skin cancer, detection techniques, diagnosis, non-invasive" for the time span of 1990–2017. From the search, relevant articles were presented, and some articles were chosen based on the pertinence. Publication trends over the years are shown in Fig. 2. This review article will be promising for researchers who plan to explore further this field.

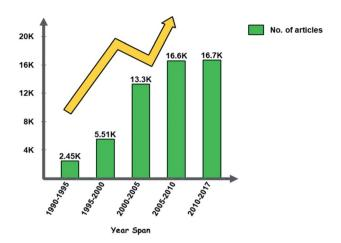

Fig. 2 Publication trends over the years for skin cancer articles

## Skin cancer detection and diagnosis

Fig. 3 shows the road map of skin cancer diagnosis over the years. In this section briefly explained about the principle and detection mechanisms involved in skin cancer diagnosis as shown in Fig. 4. Along with that presented the currently practiced skin cancer diagnosis methods and techniques.<sup>12</sup>

#### Principles and mechanisms involved

**Optical.** When the light is passed into the tissues, the light gets scattered within the tissues of the skin. The change in the property of the reflected light is used for diagnosis. Advanced biochemical markers are also developed with respect to cancerous tissue and specific wavelengths are used to enhance the contrast of the tissue by absorbing light. 44,15

Photodynamic based. In order to detect the presence of tumor cells, a photosensitive marker is introduced into the particular area. Protoporphyrin IX is formed as a result of chemical reactions inside the body, which is absorbed by the healthy cells but gets accumulated in the tumour cells. When the resectoscope is introduced into the area, under blue illumination the accumulated pigment in the tumour cells emit red fluorescence and normal cells will be in blue. To provide contrast for photodynamic diagnosis (PDD) yellow-light filter is specially designed which enhances the red fluorescence. Skin lesions using photodynamic diagnosis are based on the fluorescent properties of an exogenous and endogenous compound

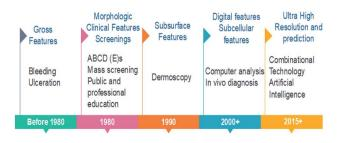

Fig. 3 Roadmap of skin cancer diagnosis.

# **Principles and Mechanisms**

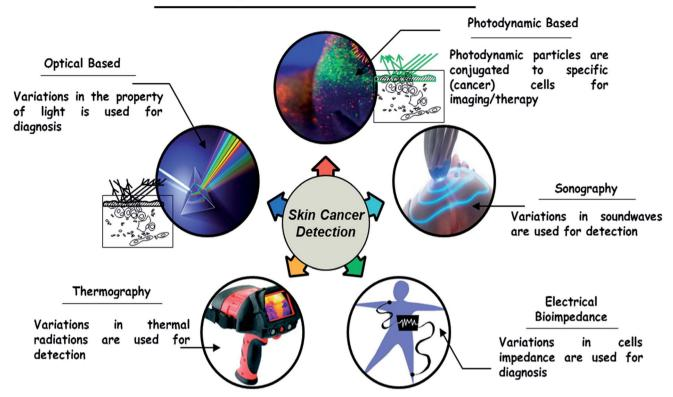

Fig. 4 Principles and mechanisms for skin cancer detection.

in response to illumination. Stimulation of photosensitizers is made to produce the photodynamic effect when a certain wavelength of light is exposed to it. $^{12,16}$ 

Sonography. Sound waves are used in this approach. After transmitting sound pulses into the body, some of the sound waves get reflected back to the probe, while some travel on farther until they arrive another boundary and get reflected. The reflected waves are sensed by the probe and relayed to the machine. The changes in the property of sound waves are used in this technique. Sonography is used to assess skin lesion depth and margins before doing the biopsy and also used to classify adjacent lymph nodes whether it has become cancerous or not. This is added to a patient's protocol to clarify lesion depth, identify margins for excision, and determine lymph node. It has the ability to differentiate benign from malignant skin cancer. It is used to identify metastatic lymph nodes visually, which avoids unnecessary removal of lymph nodes. The main advantage is that it gives the accurate results of measuring skin cancer lesion thickness.17

Electrical bio-impedance. The electrical impedance of skin, when measured by topical application of electrodes, is dominated by the high resistance of the stratum corneum. Changes in stratum corneum hydration or structure can be followed by electrical measurements at low frequency. Stratum corneum must be bypassed to measure the living epidermis and dermis. Direct contacts of microneedles on stratum corneum penetrate and measure the electrical activity underlying the skin.<sup>18</sup>

Thermal imaging. Thermography is based on the phenomenon that any object of a temperature above absolute zero emits electromagnetic radiation. There is a definite relationship between the surface of a body and the intensity and spectral composition of its emitted radiation. By determining its radiation intensity, the temperature of an object can thereby be determined in a non-contact way. The human skin is a thermal interface with the human environment. Temperature distribution on the skin will be emitted in the infrared band that is useful in imaging the thermal distribution. Infrared cameras are used in clinical medicine to map the thermal distribution in the human body. Stress is applied to the imaging region so that the liquid crystal plate directly over the body make useful in capturing the image. Thermal imaging can also be performed in a non-contact manner through the infrared camera of high sensitivity. Comparing to other techniques which have false negative reports at a high probability, thermography provides high accuracy.19

# Techniques and methods

#### Photography

Total Body Photography (TBP) is also known as mole mapping which is used to identify patients with numerous nevi and changes in the lesions during regular skin examinations.<sup>20</sup> TBP uses the digital camera for recording and storing the images as shown in Fig. 5. Using a high-resolution, professional medium-

Review RSC Advances

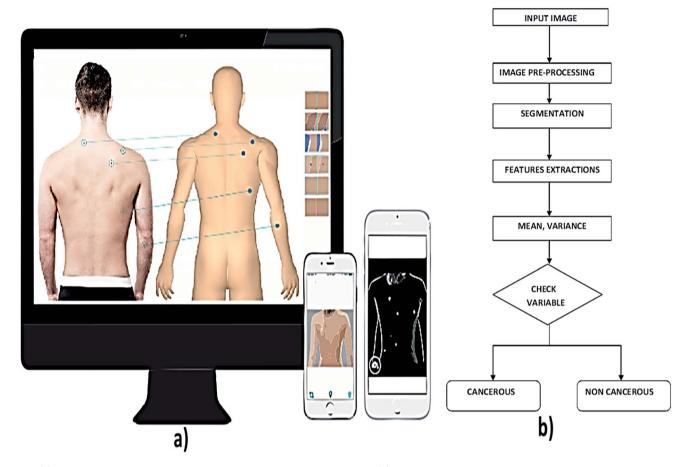

Fig. 5 (a) Illustrates the total body imaging using photographic devices and (b) shows general steps in image processing technique for skin cancer diagnosis. Reproduced under CC license form ref. 43.

format camera, images are taken from the subjects by implementing the camera at different poses and position of the subject to get accurate results. Once the image is taken, it is digitally processed using mirror body mapping software. Sum of all the images is analyzed using this software. The software later generates an interactive, stand-alone program (Derma-Graphix) containing the patient's body map. This stand-alone Derma-Graphix body map, which is given to the patient using USB 2.0, tier 1 thumb drive. This system can also be performed at home by oneself, but the cost of equipment is high.

Lynn T. Dengel, Gina R. Petroni and Craig L. Slingluff *et al.* had a significant finding of photography method in screening of skin cancer, but it is not used widely used due to time and cost.<sup>20</sup> In this technique, captured the surface images of the skin to identify suspicious and pigmented lesions in high-risk patients primarily. Image processing algorithms are applied to the captured images for detecting any abnormalities in the skin. The segmentation technique which is used to detect the skin lesion is classified as region-based segmentation and neural edge detection. In region-based segmentation method, the optimal threshold is determined iteratively by an isodata algorithm. In neural network edge detection, an approximate closed elastic curve between the recognized neural network edge patterns is fitted.<sup>25</sup>

Computer-aided decision tools are essential in medical imaging for diagnosis and evaluation of various diseases.26 The acquired image from the subject using high-resolution camera is pre-processed to reduce the artefacts. To overcome the artefacts like the presence of hair in the image, mean, median, Gaussian and anisotropic filters are employed. It is followed by the detection of the lesion by image segmentation technique that partition the image into disjoint areas that are homogeneous concerning a chosen property such as luminance, colour, and texture. Next process is feature extraction.27 The extraction process takes by ABCD rule that checks the symmetrical, border, colour, and the diameter of the acquired image. Once the lesion is localized, different chromatic and morphological features can be quantified and used for classification.28 In the classification part, bringing out the algorithm in the examination process combines visual processing with deep learning.29 In deep learning, the computer is trained to figure out a problem rather than having the answers programmed into it.

The computer-aided technique is used to segment the melanocytes in the images taken from the skin. This segmentation is made mostly to reduce the local intensity variant. The mean-shift algorithm is adapted.<sup>30</sup> The digital images of melanoma skin lesions can provide information about the skin cancer at an early stage without performing any skin biopsies.<sup>31</sup>

Table 1 Recent reports on photography based techniques for skin cancer diagnosis

| S. no. | Description   | Upside   | Downside   | Accuracy, sensitivity, specificity   | Ref. |
|--------|---|--|--|--|------|
| 1      | Optical threshold is determined in region<br>based segmentation, whereas an<br>approximate closed elastic curve between<br>the recognized neural network edge<br>patterns is determined in neural network<br>edge detection | Best performance for<br>lesions with a range of<br>different border<br>irregularity                            | Iterative thresholding technique is required                                 | _  | 25   |
| 2      | Different digital images have been analyzed based on unsupervised segmentation techniques followed by feature extraction techniques   | _  | Provides erroneous<br>results if not all analysis<br>carried out accordingly | Accuracy (Acc): 0.9748,<br>sensitivity (Se): 0.8624,<br>specificity (Sp): 0.9857 | 31   |
| 3      | The mathematical morphology is used for segmenting the skin lesion in this method   | Identification of skin<br>lesion is clear  | High cost and consume more time  | Se: 85.71%   | 32   |
| 4      | Delaunay triangulation is an accurate process for detecting the benign lesions, doesn't require training. Extraction of binary mask of the lesion is made   | Accuracy level is high   | Time consumption is more   | Se: 93.5%, Sp: 87.1%   | 33   |
| 5      | Polarized light is used for illumination and found that if plane of polarization is parallel then enhanced image is obtained if the plane of polarization is perpendicular then wrinkles or surface details disappear       | Patient worry is reduced   | Consumes more time   | _  | 44   |
| 6      | Smallest lesion of 1 mm is detected using photography technique and differentiation of melanoma and nonmelanoma is detected using high resolution camera  | Thinner melanomas are<br>detected  | Cost is high   | _  | 24   |
| 7      | Lower melanoma site region is detected using digital photography  | Patient self-screening can be done   | Cost is high   | _  | 45   |
| 8      | Pigmented lesion in the human body is<br>detected using TBP which is useful in<br>detecting the early stages of melanoma  | Minute lesions can be differentiated using this technique  | Instrumentation set up covers larger area                                    | _  | 46   |
| 9      | Incipient melanoma is detected using combination of both dermoscopy and photography in which accuracy of result is obtained   | Not only detects the<br>macroscopic changes<br>and also the detection<br>of dermatoscopic<br>changes over time | Considerable<br>proportion of<br>melanomas<br>misclassified as benign        | _  | 47   |
| 10     | Melanoma is detected in the initial<br>growth stage itself with diameter of<br>>6 mm and baseline images were<br>obtained   |  | Cost is high   | _  | 48   |
| 11     | Found that combination of total body examination, TBP and dermoscopy provides accurate result in detecting the early stage of melanoma  | High resolution and sensitivity  | Cost is high   | _  | 49   |

The mathematical morphology has been used for segmentation for proper identification of skin lesion area. Using TBP, different shape, texture and colour features are extracted and malignant melanomas have been classified sensitively.32 Delaunay triangulation is a technique used to extract a binary mask of the lesion region, which doesn't require any training. This is highly accurate when dealing with benign lesions, while the segmentation accuracy significantly decreases when melanoma images are processed. Geometrical and colour features were extracted from the binary masks generated by the algorithm for classification, which gives accurate results for melanoma detection.33

Computer-aided diagnosis extended its framework for the detection of skin cancer in recent years. The detection of melanoma skin cancer in the early stage will be very useful to cure it and safeguard the life of the affected individuals. Authors Abdul Jaleel, Sibi Salim, R. B. Aswin et al. found that based on imaging techniques and artificial intelligence the result of computer-aided detection of skin cancer is based.34 Computer vision plays a vital role in medical image diagnosis. Reported the computer-aided diagnosis for the pigmentations of skin lesions to determine the presence of skin cancer by performing the boundary detection.35 Skin lesions can also be analysed by qualification of degree of symmetry. The other paper explains

that melanoma can be diagnosed by wavelet and texture analysis.<sup>36</sup> The texture features were derived from the wavelet decomposition and the border features were collected from the lesions borders and the selections of such features were collected by using the gain-ratio method. That was computationally efficient for the melanoma diagnosis. In recent years, computer-aided diagnosis extended its framework in mobile technologies and in cloud platforms. By this method, the system can able to classify the lesions by identifying the moles in skin images and classify them accordingly as melanoma, benign and nevus lesions.<sup>37</sup> Computer diagnosis can also be used as a preventive tool in the detection of skin cancer *via* mobile phone applications. By using this technique, the mela-

nocytes can be separated from the histopathological images.<sup>38</sup>

Smartphone plays an active role in medical diagnostic of skin cancer by considering the sensitivity, specificity etc. The non-clinician users can easily differentiate the malignant and benign tumours.39 Through the computer-aided method, the patients can identify the skin cancer without going to the hospital. 40 Computer-aided diagnosis can be carried out in the field of image processing, pre-processing, feature extraction, segmentation and classification of demographics images.34 Computer-aided melanoma diagnosis is used to provide the support to the physicians in enhancing the sensitivity and specificity in the diagnosis of melanoma condition. To capture the images of skin lesions, optoelectronic probe were used.41 One of the articles reveals that computer-aided diagnosis can be used to detect the early stage of melanoma by applying the image processing technique. Images can be analysed based on ABCD technique which involves asymmetry, border, colour, diameter etc. From the skin lesion images, the above parameters were collected by considering the texture, size and shape of the image.26 These features were extracted from the images and it was further processed for image segmentation. The extracted features were used to distinguish the normal skin and the melanoma cancer lesions as shown in Fig. 5b. The other methods deal with the image processing in which the images of the affected areas are captured by using the camera of the mobile phone by moving the diffraction grating. Thus the skin cancer can be diagnosed.42 Recent updates on photography techniques for skin cancer diagnosis are summarised in Table 1.

#### Dermoscopy

Dermoscopy is also known as dermatoscopy or epiluminescence microscopy that is useful in examining the skin lesions. <sup>50</sup> Conventional instrumental set up for dermatoscopy includes a magnifier (×10), a non-polarised light source, a transparent plate and a liquid medium between the device and the skin so that skin reflections can be avoided. Modern dermoscope as shown in Fig. 6, do not use this liquid medium; instead, it uses polarised light that eliminates the skin reflection. <sup>51</sup> From this method, the non-cancerous and cancerous condition can be known. Basically, this dermoscope operates under three modes, first is, non-polarised in a contact manner, second is polarised light in a contact manner then the third

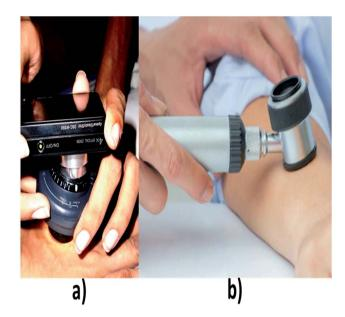

Fig. 6 (a) and (b) shows different types of dermoscopes. (a) Reproduced under CC license from ref. 71.

mode is polarised light in a non-contact manner. The main advantage of using polarized light is, it provides better visualization in deeper skin structures whereas for non-polarized the information will be only on the superficial layer of skin.<sup>52</sup> In this system, the accuracy level is increased based on the experience of the clinician.<sup>53</sup>

Dermoscopy shows subsurface structures of the skin with the use of handheld devices that extend optical light ray penetration beyond the skin surface and minimize surface reflection. In contrast, naked eye examination limits visualization of certain skin structures because the stratum corneum has reflective properties. Dermoscopy plays an important role in the diagnosis of skin cancer. It has higher discriminating power than a clinical analysis. The report made by Marie-Lise Bafounta, Alain Beauchet, Philippe Aegerter, on the diagnosis of melanoma skin cancer shown that sensitivity and the specificity54 obtained by dermoscopy techniques were comparatively higher than clinical analysis. Skin lesion on the face was usually diagnosed by comparing the dermoscopic features of lentigo senilis and lentigo malinga55 based on logistic regression method. Dermoscopy plays a crucial role in distinguishing the melanoma cells from benign cells with the help of various diagnostic tools<sup>56</sup> such as pattern analysis, ABCD rule, Menzies method, and 7-point checklist. The dermoscopic studies were made on 20 pigmented skin lesions<sup>57</sup> based on the pattern analysis and the results were found to be more accurate. Dermoscopy techniques are used to analyze the vascular structure58 of melanocytic and non-melanocytic tumors based on their morphological behaviour of the skin. Dermoscopy extends its application in early diagnosis of malignant melanoma and differential<sup>59</sup> diagnosis of pigmented lesions of the skin by in vivo methods. The study was made on 2522 skin cancer subjects60 based upon the accuracy rate, dermoscopy techniques showed better results than conventional technique, but

Table 2 Recent reports on dermoscopy techniques for skin cancer diagnosis

| S. no. | Description  | Upside   | Downside   | Acc, Se, Sp                       | Ref. |
|--------|--|--|--|-----------------------------------|------|
| 1      | Dermoscopy significantly has higher discriminating power than the clinical analysis. The sensitivity and the specificity ranges obtained from diagnosis of melanoma were found to be 0.75 to 0.96 and 0.79 to 0.98 respectively                                    | More accurate than<br>clinical examination for<br>the diagnosis of<br>melanoma in<br>a pigmented skin lesion | Requires experience for better diagnosis                             | Se: 0.75–0.96 and<br>Sp: 0.79–0.9 | 54   |
| 2      | Compared the dermatoscopic features of lento senilis and lentigo malinga on the face by using logistic regression analysis   | Analysis is easy   | Resolution is low  | Se: 93.8% and<br>Sp: 52.3%        | 55   |
| 3      | Dermoscopic images of the skin lesions<br>were analyzed using 2-step diagnostic<br>methods   | Good computational capability  | Various algorithms are needed  | Se: 64.8% and<br>Sp: 72.8%        | 56   |
| 4      | Dermoscopic images of 20 pigmented<br>skin lesions were evaluated based upon<br>the menzie's method and ABCD rule and<br>pattern analysis. It was found that results<br>of pattern analysis were comparatively<br>more accurate than any other methods             | Web-based training is<br>an effective tool for<br>teaching dermoscopy  | Involves training of practioners                                     | Acc: 62.8%                        | 57   |
| 5      | The vascular structure of melanocytic<br>and non-melanocytic skin tumours were<br>evaluated based upon the morphological<br>features   | High resolution  | Analysis of distinctive<br>vascular structures is<br>required        | Se: 81.1%                         | 58   |
| 6      | Dermoscopy helps in early diagnosis of melanoma cancer by <i>in vivo</i> methods   | Early diagnosis of melanoma  | Resolution is low  | Acc: 5% to 30%                    | 59   |
| 7      | Primary physicians made study on 2522<br>skin cancer subjects and the accuracy<br>level were compared with the existing<br>system  | Improves the ability of<br>physicians to triage<br>lesions suggestive of<br>skin cancer                      | Involves physician<br>training, algorithm and<br>expert consultation | Se: 54.1%, Sp: 71.3%              | 60   |
| 8      | The studies were made on 35 healthy pregnant women and 35 age-matched female controls. The analysis showed that the pregnancy leads to significant modifications in PSL, especially with respect to globules, pigment network, and architectural order or disorder | Local intensity variant is done  | Consumes more time to diagnosis the cancer                           | Se: 79.3%, Sp: 93.18%             | 66   |
| 9      | In this method, the dermoscopic images<br>obtained from the subject were analyzed<br>based on border detection   | Fast and accurate border detection   | Requires a series of process algorithms                              | _                                 | 62   |
| 10     | Through the dermosccpy technique the<br>non-melanoma skin cancer were<br>detected and the accuracy was high  | Identification of skin lesion is clear   | Only detects the non-melanoma cancer.                                | _                                 | 68   |
| 11     | In dermoscopic images, the diagnosis of melanoma can be easily identified by irregular streaks   | Accuracy level is high   | Only includes the analysis of irregular streaks                      | Acc: 76.1%                        | 69   |
| 12     | Demonstrated the classification of skin lesions using a single deep convolutional neural network (CNN), trained end-to-end from images directly, using only pixels and disease labels as inputs  | The CNN achieves<br>performance on par<br>with all tested experts  | Involves CNN<br>computing platform                                   | Acc: 72.1 ± 0.9%                  | 70   |

the main drawback of this technique is that it requires a highresolution camera to capture the images of skin lesions.

Boundary detection technique which uses gradient vector flow for detecting the boundary is explained. The initialization method is automatic which makes the skin lesion border determination fully automated. The unsupervised approach for skin lesion images based on modified version of JSEG algorithm for detecting the border is used. The border detection error is quantified by a metric which uses manually determined

borders by the dermatologist. <sup>62</sup> An approach which is based on detecting the border using statistical region merging algorithm is reported. The border detection error is quantified by a metric which has three sets of dermatologist determined border as the base. This method is compared with four states of automated methods. <sup>63</sup> A new method to detect and visualize the pigment network structures in the images already extracted has been reported. This detection is based on the automatic detection of the edges of pigment network structure which forms cyclic

Review Ultrasound Ultrasound Transducer **Ultrasound** Array ulsed NIR aser Light coustic PAI

Probe

Fig. 7 Integrated real-time photoacoustic/ultrasound imaging

graphs. The extracted image is first pre-processed which gives the binary image; the binary image is then converted into graph and cyclic subgraphs which corresponds to the skin texture. These cyclic subgraphs are filtered to remove round structures.64 The mobile application uses the image processing technique for the prevention of melanoma. This system comprises of a microscope and a smartphone. The microscope is to image the area of skin, whereas smartphone is to get the output.65 The artefact is removed, and the borders of the lesion are detected by using border detection technique in the captured images.39

Dermoscopy also employed in the diagnosis of melanoma condition in pregnant women. The study was made on 35 pregnant women<sup>66</sup> and the results showed that the pregnancy leads to significant modifications in pigmented skin lesions. Border detection<sup>67</sup> method was used in dermoscopy techniques to enhance the accuracy level of the diagnosis of skin cancer. Mostly for non-melanoma<sup>68</sup> skin cancer such as SCC and BCC are diagnosed by dermoscopic methods due to its high resolution. Using dermoscopy, the irregular streaks in melanoma can be detected by performing a three-way classification of streaks which involves regular, absent and irregular in a pigmented skin lesions.<sup>69</sup> Esteva et al., employed the deep convolutional neural network to classify melanoma and non-melanoma skin cancer.70 Latest reports on dermoscopy techniques for skin cancer diagnosis are summarised in Table 2.

#### Ultrasound

The ultrasound signal originates from the mechanical oscillations of many crystals in a transducer, which is excited by electrical pulses, this effect is called as the piezoelectric effect. Piezoelectric materials are ideal for this.72 The typical transducer consists of a disk-shaped piezoelectric element that is

made vibrating by applying an electrical impulse via an electrode on each side of the disc. Likewise, the echo returning to the disk makes it vibrate, creating a small electrical potential across the same two electrodes that can be amplified and recorded.73 In modern clinical scanners, the transducer consists of hundreds of small piezoelectric elements arranged in a 1D array packed into a small enclosure.74 Thus the generated acoustic waves propagate in the fluid or surrounding tissues, from where these structures reflect the echoes which are collected back in the transducer which then transforms into electrical energy.75 This signal is then processed to get the image of the tumours in a required dimensional form. Photoacoustic imaging (PAI), or optoacoustic imaging, is insensitive to photon scattering in the biological tissue and, unlike conventional optical imaging techniques, this technique makes highresolution optical visualization.76-79

Multi-spectral optoacoustic tomography (MSOT) is an imaging method that produces high-resolution optical images in scattering media, including biological tissues. This technique is also known as functional photoacoustic tomography. MSOT illuminates tissue with light of transient energy, typically light pulses lasting 1-100 nanoseconds. The tissue absorbs the light pulses, and as a result undergoes thermo-elastic expansion, a phenomenon known as the optoacoustic or photoacoustic effect. This expansion gives rise to ultrasound waves (photo echoes) that are detected and formed into an image as shown in Fig. 7.80-82 The process is carried out with the help of computer where the image displayed on the screen is useful in diagnosing the lesions.83 The images are obtained in vertical sections are both the resolution and penetration vary according to the frequency. A retrospective study examined the usefulness of high-frequency ultrasound in the diagnosis of BCC through the identification of hyper-sonographic spots. This study

RSC Advances

Table 3 Recent reports on ultrasound based techniques for skin cancer diagnosis

Open Access Article. Published on 06 ágúst 2018. Downloaded on 14.7.2025 18:37:38.

This article is licensed under a Creative Commons Attribution 3.0 Unported Licence.

Signal used Description Upside Downside Acc, Se, Sp Ref. S. no. Hypo-echoic is 1 20 MHz Sonography with 20 MHz frequency is Definite differential 17 identified easily with used as an pre-operative diagnosis of diagnosis is not malignant melanoma greater tumour possible thickness 2 40 MHz It is the superior, non-invasive High resolution Microscopic 85 method for the detection of BCC examination is still required 3 7.5-20 MHz The probe which is used has a high It is used to find the Resolution is less 84 frequency which can detect the three depth of melanoma layers of the skin 100 MHz It uses imaging technique which uses Detailed visualization Image acquisition takes Resolution (res): 86 the transducer of frequency 95 MHz, of the upper skin layers much time 8.5 μm whose resolution is high as compared with 20-40 MHz sonography 5 20 MHz B-scanning ultrasound with 20 MHz High-performance Not good in Se: 100%, Sp: 93% 74 frequency is interfaced to the screening tool to assist discriminating between computer and assessed acoustic in the discrimination benign naevi, and shadowing and entry echo line between BCP melanoma. Accuracy of enhancement for 29 basal cell detecting melanoma is papillomas (BCPs) and 25 melanomas not that accurate 6 7.5 MHz Fine-needle aspiration cytology The procedure is Ultrasound guides the Se: 94.6% and 96 procedures were performed in Sp: 100.0% painless and well process and is melanoma patients with palpable tolerated by patients minimally invasive tumors or non-palpable, ultrasonically suspicious lesions. Device was interposed between needle and syringe which was vacuum valued 7 7.5-15 MHz Ultrasound B-scan is a technique Quick and reliable Only in combination Se: 89.2%, Sp: 99.7% 97 used for detection of regional with cytologic melanoma examination of fineneedle aspirates, allows definite diagnosis 13 and 20 Intralesional vascularization is Simple and reliable. Se: 100% and Requires experienced 87 MHz assessed by the use of coupled highoperators Sp: 100% frequency sonography and color Doppler Less than 15 Ultrasound is used as an imaging Parameters are 83 Photo damage occurs MHz technique which uses transducer of quantified. superior designs Ultrasonography is used to produce Se: 99.2%, Sp: 99.7% 10 7.5-10 MHz Used to distinguish The quality of a 3-dimensional size and outline of benign and malignant information depends the lesions heavily on the tumors examiner's skill and experience Evaluated the distribution of 11 7.5-13 MHz Suitable only for follow 99 metastases from scar of primary to up cases the regional lymph node with subjects of cutaneous melanoma 12 20 MHz Ultrasound technique distinguishes Frequency of probes Se: 100%, Sp: 79% 90 the nevi from melanoma using probes differs for various types of different frequencies of lesions 13 20, 75, 100 Thickness of melanoma is assessed Information about the Sometimes may be Se: 99%, Sp: 100% 88 MHz using different frequency in the dermatology is overestimated due to provided completely transducer probe. Among all the infiltrate process frequency, using 7.5 MHz in transducer proves to be more versatile in detecting the thickness of melanoma 14 10-100 MHz Asymmetry of the tumour is Deepest tissues are also Pigments (melanin) of Se:92% 91 the skin cannot be determined by applying the gel on the analysed. skin surface and examining with the detected ultrasound with different frequencies

Table 3 (Contd.)

| S. no. | Signal used | Description  | Upside   | Downside   | Acc, Se, Sp               | Ref. |
|--------|-------------|--|--|--|---------------------------|------|
| 15     | 20-100 MHz  | The sonographic findings in common<br>benign and malignant skin tumors,<br>inflammatory dermatologic diseases,<br>and ungual and cosmetic conditions,<br>among others, are considered and<br>compared with various systems | Discrimination is better<br>for different cutaneous<br>layers  | Visualization problem arises   | _                         | 93   |
| 16     | 15-22 MHz   | Demonstrated use of sonography in<br>facial BCC diagnosis. A comparative<br>discussion was reported with other<br>methods of assessing tumours and<br>invasion besides sonography  | Doesn't have any radiations  | Provides only preliminary detection  | _                         | 94   |
| 17     | 20 MHz      | High resolution ultrasound is used to detect metastases in melanoma subject by monitoring lymph nodes.   | Early detection of recurrences can be made.  | Not clinically used due to high cost   | Se: 65%, Sp: 99%          | 98   |
| 18     | 20 MHz      | Hyperechoic spots of BCC tumors are<br>analysed using retrospective analysis<br>of ultrasound examinations   | Less expensive   | Quality depends upon operator's skill  | Se: 79%, Sp: 53%          | 95   |
| 19     | 7.5–100 MHz | Reported that sonography was effective at determining lesion thickness, defining lesion borders, and aids to identify whether lymph nodes are metastatic   | Can be used to obtain<br>measurements of skin<br>cancer lesion thickness<br>and can define lesion<br>boarders. It can further<br>delineate metastatic<br>lymph nodes | Applicable only for<br>screening method and<br>not used widely by<br>physicians due to lack<br>of data's proving its<br>accuracy level | Se: 90.74%,<br>Sp: 98.89% | 92   |

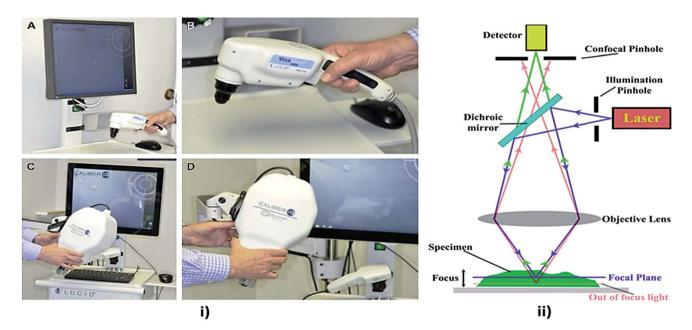

Fig. 8 Confocal microscopy imaging technique. In image (i) (A and B) showing hand held RCM probes and (C and D) showing wide probe RCM, reprinted from ref. 110 with permission from Elsevier, and (ii) showing its mechanism, reproduced under CC license from ref. 111.

concludes the conflicts between hyper-sonographic spots *versus* hypersonic spots in differentiating BCC and melanoma.<sup>12</sup>

Sonography is the pre-operative studies which measures the thickness of the tumor and internal echo density.<sup>17,84</sup> Ultrasound of B-scan technique is interfaced with the computer

which uses 20 MHz frequency transducer in acquiring the image.<sup>74</sup> 40 MHz ultrasound gives higher resolution than 20 MHz.<sup>85</sup> El Gammal *et al.* demonstrated the detection of melanoma using 100 MHz frequency which provided higher resolution and detailed visualization of skin layers.<sup>86</sup> High-

Table 4 Recent updates on confocal microscopy techniques for skin cancer diagnosis

| S. no. | Signal used            | Description  | Merits   | Demerits   | Acc, Se, Sp  | Ref. |
|--------|------------------------|--|--|--|--|------|
| I      | 633 nm                 | Imaging is based on the detection of singly backscattered photons from the optical section and contrast is due to the relative variations in refractive indices and sizes of organelles and microstructures  | RCM imaging with optical sectioning of 2–5 $\mu$ m and resolution of 0.5–1.0 $\mu$ m can be performed  | Results vary according<br>to the expertise in the<br>clinical field                                      | For melanoma, Se: 93% and Sp: 78% and for BCC, Se: 92% and Sp: 91% | 112  |
| 2      | 820 nm                 | Light emitted by a laser diode (a safe wavelength for patient and operator) is reflected, directed through a small pinhole, and arrives at the detector, where an image is formed of horizontal sections of the different layers of an area of the skin depicting intracellular structures | Used in combination as complementary imaging tools, all those techniques will provide detailed, higher sensitivity, information about field cancerization, with increased specificity for higher accuracy of diagnosis and delivery of optimal treatment | High cost  |  | 101  |
|        | 450–650 nm             | Testing the feasibility of a new<br>mosaicing algorithm for<br>perioperative RCM imaging of non-<br>melanoma skin cancer margins on<br>patients during Mohs micrographic<br>surgery (MMS)  | Video acquisition and<br>video-mosaicing have<br>improved RCM as an<br>emerging tool   | Cost is high   | _  | 113  |
|        | 450 nm                 | Described dermoscopic and confocal<br>features of 2 couples of similar<br>lesions in order to achieve the correct<br>diagnosis and the best therapeutic<br>approach  | Simple technique to implement  | Difficult to diagnose<br>lesions such as pink<br>tumors  | _  | 114  |
|        | _                      | Reported that in three children RCM examination of cutaneous lesions of Langerhans cell histiocytosis showed specific signs correlated to histopathology   | Aids in decision making for biopsy   | Cost is high   | _  | 115  |
|        | _                      | Confocal microscopy a non-invasive tool for detection of various skin disorders such as melasma and vitiligo or melanocytic lesions such nevi and melanoma   | Both hypopigmentary<br>and hyperpigmentary<br>disorders can be<br>evaluated using<br>confocal microscopy   | Cost of equipment is expensive   | _  | 105  |
|        | 720–950 nm             | Development of integrated system of<br>both confocal microscopy and Raman<br>spectroscopy in the evaluation of<br>melanoma   | In depth microstructure<br>analysis is performed<br>using this microscopic<br>technique  | Integration of this system cost is high  | _  | 106  |
|        | 830 nm                 | Multimodality imaging technique<br>using high resolution microscope,<br>different cellular level features are<br>observed  | Among the non-invasive<br>techniques, reflectance<br>confocal microscopy<br>imaging is unique to<br>provide cellular details   | Difficulty in<br>distinguishing<br>dendritic melanocytes<br>in pagetoid pattern<br>from Langerhans cells | Se: 96.6% Sp: 89.2%  | 107  |
|        | 488 to 700<br>nm       | Point source of light emitted by laser<br>chamber falls on the tissue layer to<br>provide the refractive property of<br>normal and melanocytic skin  | Real time imaging can<br>be performed  | Detection of tumor in<br>the superficial layer<br>with RCM is limited                                    | Se: 97.3%, Sp: 72.3%   | 108  |
| 0      | 630, 660 and<br>830 nm | Combination of confocal microscopy<br>and multispectral polarized light<br>imaging (MSPLI) provide imaging in<br>cellular level  | Good correlation of result equal to histology  | Small field of view  | _  | 109  |

frequency sonography which is coupled with color Doppler gives 100% specificity and 100% sensitivity in detection of melanoma. The strength of the lesions. Ultrasonography is used to produce 3-dimensional imaging and detects the border of the lesions. White

light digital photography in combination with reflex transmission imaging, which is a form of high-resolution ultrasound used to classify the pigmented lesions. 90 Contrast-enhanced ultrasound is used to study the primary lesion and gives

Diode Laser (785 nm) Spectrograph Single Fiber Bundle Calibration Fiber **CCD Camera** Raman VPT Grating b) a)

Fig. 9 Raman spectroscopy technique. In image (a) showing hand held probe, (Courtesy of Verisante Technology Inc., Canada; with permission) and (b) showing the Raman spectroscopy mechanism.

Table 5 Recent reports on Raman spectroscopy techniques for skin cancer diagnosis

| S. no. | Signal used | Description   | Merits  | Demerits   | Acc, Se, Sp  | Ref. |
|--------|-------------|---|---|--|--|------|
| 1      | 1064 nm     | Using the near infrared Raman<br>spectroscopy, the molecular<br>structures of normal and abnormal<br>tissues are analysed   | Skin lesions produced<br>reproducible and<br>unique spectra   | Spectra are complex<br>and an objective<br>method for their<br>interpretation remains<br>to be developed | Acc: 94.8%   | 120  |
| 2      | 1064 nm     | Near-infrared Fourier transform<br>(NIR-FT) Raman spectroscopy was<br>used to study the molecular<br>alterations in the most common skin<br>cancer, BCC   | Can differentiate the<br>normal cells from BCC  | Needs neural network<br>for classification   | Acc: 95%   | 121  |
| 3      | 1064 nm     | Raman spectra of normal tissues<br>from benign and malignant can be<br>differentiated by cluster analysis   | Can differentiate the normal and abnormal tissues   | Complex analysis is required   | _  | 123  |
| 4      | 1064 nm     | Nonlinear neural network is used to<br>perform the Raman Spectra on the<br>skin lesions to classify the cancer cell   | The framework is highly automated   | Complex algorithms are used  | Acc: 80-95%  | 119  |
| 5      | 1064 nm     | Basal carcinoma can be diagnosed by<br>using the Nd:Yag laser at the<br>wavelength of 1064 nm   | This technique is applied to all types of tissues   | Only analysis the non-<br>melanoma cancer  | Se: 83%<br>Sp: 100%  | 124  |
| 6      | 785 nm      | Demonstrated an integrated real-time<br>Raman spectroscopy system for skin<br>evaluation and characterization,<br>which combines customized<br>hardware features and software<br>implementation | Improved the signal-to-<br>noise ratio by 16-fold   | Involves a series of processing stages   | Acc: 100%  | 125  |
| 7      | 825 nm      | Demonstrated the capability of<br>Raman micro spectroscopy to provide<br>differential diagnosis of BCC, SCC,<br>inflamed scar tissue, and normal<br>tissue <i>in vivo</i>                       | High accuracy   | Only diagnosis the non-<br>melanoma skin cancer  | Acc: 95%   | 126  |
| 8      | 1064 nm     | Discriminate analysis and partial<br>least square method is used to classify<br>the cancer tissue   | Good diagnostic accuracy  | Detection needs<br>optimum<br>instrumentation setup  | Se: 95–99%,<br>Sp: 15–54%  | 116  |
| 9      | 830 nm      | Linear least square fitting models is used to determine the biomolecules contributions  | The distribution of<br>lipids, protein, elastin,<br>collagen compounds in<br>normal and the<br>abnormal tissues can be<br>diagnosed | Samples becomes over<br>heat due to high intense<br>laser  | Acc: 91.7% (actin vs. nucleic acid), Acc: 93.1% (collagen vs. elastin vs. melanin) | 127  |

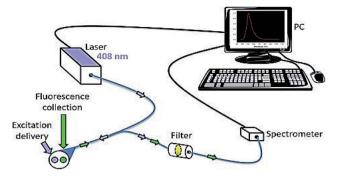

Fig. 10 Fluorescence spectroscopy. It is used to detect the skin cancer with the help of fluorophores. Reprinted from ref. 145 with permission from Elsevier.

information about the non-surgical treatment. Sonoelastography is used to study the mechanical behaviour of the skin lesions. 91,92 Melanoma appears as hypoechoic or as heterogeneous oval structure under ultrasound detection.93 Detailed anatomic data about the primary tumor is provided by sonography.94 Retrospective analysis is done by ultrasound for presurgical examinations.95 Fine-needle aspiration cytology is also used as a minimally invasive technique of ultrasound in detecting melanoma.96-98 Recent summarization of ultrasound techniques for skin cancer diagnosis is presented in Table 3.

The laser transmits nanosecond pulses of NIR light through the transducer into the tissue. This light is then absorbed inside the tissue producing a localized temporary thermoelastic expansion. This expansion leads to the emission of ultrasound, which is detected by the transducer. Finally, a photoacoustic image is generated and displayed in real-time.

#### Confocal microscopy

Confocal microscopy is a non-invasive technique that allows examination of the skin with cellular resolution. It uses a focused laser beam to illuminate a specific point within the skin and measures the reflection of light from that point as shown in Fig. 8. Multiple points are scanned across an area parallel to the skin surface to construct a grayscale image. 100 Different depths can also be imaged to form optical sections. A confocal microscope includes a light source, a condenser, an objective lens and a detector. A confocal microscope uses point illumination and a pinhole in an optically conjugate plane in front of the detector to avoid out-of-focus signal - the name "confocal".101 This configuration permits the collection of light from the single in-focus plane and dismissal of light from all out-of-focus planes. The light source illuminates a small 3-D spot (voxel) within a sample, such as skin, from which mirrored light is collected to produce a pixel. 102 The illuminated spot is then scanned horizontally over a 2-D grid to obtain a horizontal microscopic section. This process is known as "optical sectioning" of the image in a series of horizontal planes stacked vertically to produce an image pixel by pixel, with an axial thickness of 2-5 µm.103 This property enables a confocal microscope to look at a slice in the body of a thick semitransparent sample, whereas, conventional microscopes visualize all the planes contemporarily.

Confocal microscopy provides the capacity for direct, noninvasive, serial optical screening for thick, living specimens with least of sample preparation as well as a minimal improvement in lateral resolution, commonly called reflectance confocal microscopy (RCM). In vivo RCM is a non-invasive technique that allows examination of the skin with cellular resolution. Resolution is almost comparable to the conventional histology. It has the advantage of allowing the clinician to do a "virtual biopsy" of the skin and obtain diagnostic clues while minimizing unnecessary skin biopsies. 104

Various skin disorders of which both hyper-pigmentary and hypo-pigmentary lesions can be detected using confocal microscopy. 105 Also in combination with Raman spectroscopy at various wavelength, confocal microscopy provide better cellular details. 106 The recent study involves the usage of vivascope 107 with the extended version which offers better imaging. From 488 to 700 nm, the laser source can be used to illuminate the tissue non-invasively to know the depth nature of tissues and its complications. 108 Multispectral polarized light imaging (MSPLI) and confocal microscopy combination provide better accuracy details in results rather an individual system.109 Recent progress in confocal microscopy techniques for skin cancer diagnosis is presented in Table 4.

#### Raman spectroscopy

Raman spectroscopy is a technique which is used to discover various modes in a system which involves vibrational, rotational and other low-frequency modes. The detailed setup of Raman spectroscopy is as shown in Fig. 9. It depends on Raman scattering of monochromatic radiations, usually from a laser in the visible, near infrared and near UV rays.116 In Raman scattering, inelastic collisions take place between the photons of an irradiating laser beam and the sample (or tissue) molecules.117 The obtained spectra can be processed and analyzed in order to provide automated feedback at the time of measurement. 118 This system provides better sensitivity in differentiating the tissues.119

One of the article deals with the classification of skin lesion using Raman spectra by a non-linear neural classifier. 120 The classification model is highly probabilistic and automated. This model involves the feature extraction for Raman spectra and a fully adaptive robust feed-forward neural classifier. The component analysis of Fourier transform Raman spectra of ex vivo basal carcinoma can be diagnosed by using the Nd:Yag laser at the wavelength of 1064 nm acting as an excited source in FT Raman RFS100/s spectrometer. 121 Thirty-nine set of human skin samples were collected. Among the 39 samples, 18 samples were found to be histopathologically diagnosed as non-diseased and 21 samples were found to be BCC. Raman microspectroscopy is mostly done on in vivo method. It is a noninvasive, automated and real-time application to diagnosis the non-melanoma skin cancer which includes both BCC and SCC which can calibrate the sample within less than 1 second.122 By using the confocal Raman system1 with a handheld probe, the

Table 6 Recent reports on fluorescence spectroscopy techniques for skin cancer diagnosis

| S. no. | Signal used  | Description   | Merits  | Demerits  | Acc, Se, Sp       | Ref. |
|--------|--|---|---|---|-------------------|------|
| 1      | 300 nm   | The tumours are differentiated by the fluorescence intensity  | High sensitivity  | Samples become darker if proper dying agent is not provided   | _                 | 133  |
| 2      | 442 nm   | Fluorescent agent is employed to analyze the bio molecule distribution  | Distribution of bio<br>molecule can be<br>analyzed easily               | Applicable only for detecting non-melanoma  | Se: 96.6%         | 134  |
| 3      | 360–600 nm   | Fluorescence spectra is used to<br>classify the tumors at the wavelength<br>of 436 nm and 440 nm  | Short excitation source is enough                                       | Less feasible   | _                 | 135  |
| 4      | 630 nm   | Suppression of cytokine production is recorded  | Cytokine production can be analysed                                     | Two common side<br>effects of PDT are<br>cutaneous<br>photosensitization and<br>systemic<br>immunosuppression | Acc: 83%          | 136  |
| 5      | 442 nm   | A non-invasive diagnostic tool to<br>identify diseased tissue and normal<br>tissue from the absorption property of<br>the chromophores  | High resolution   | Need high and<br>optimum level of<br>instrumentation setup  | _                 | 137  |
| 6      | 410 nm   | Laser-induced fluorescence<br>spectroscopies are used to detect the<br>skin cancer by <i>in vivo</i> methods<br>without biopsy  | Can able to differentiate<br>the normal tissue from<br>malignant tissue | Highly engaged to<br>external noise that<br>disturbs the<br>measurement                                       | _                 | 138  |
| 7      | 300 nm for<br>epidermal<br>tryptophan<br>and 330 to<br>400 nm for<br>dermal<br>collagen<br>crosslink | The fluorescence intensity of dermal collagen is generally lower in tumour than in the normal tissues   | Abnormality in malignancy condition can be estimated easily             | It requires endogenous<br>fluorescence for<br>diagnosis   | _                 | 139  |
| 8      | 650–750 nm   | The tumours can be detected by using a tunable light source along with CCD camera   | -   | High cost   | _                 | 140  |
| 9      | 355 nm and<br>440 nm   | Two ultrafast lasers were used at 355 nm that excites the auto fluorescence   | High resolution   | External probe is required  | _                 | 141  |
| 10     | 785 nm   | From the images of the pigmented<br>skin lesions, both the fluorescence<br>and reflectance were studied   | High sensitivity  | Cost is high  | _                 | 142  |
| 11     | 292 nm for<br>tryptophan<br>and 377 nm<br>for collagen   | The sampling points for Raman spectroscopy were chosen by auto fluorescence segmentation. It's function is to diagnose the BCC in sampled tissue during the Mohs micrographic surgery which is much faster than frozen section histopathology | Classification of skin<br>lesions can be made<br>easy                   | Segmentation is<br>required to analyse<br>whether the surgery is<br>needed or not                             | Se: 100%, Sp: 92% | 143  |
| 12     | 400 and 2400<br>nm   | Cancer tissue can be diagnosed by<br>synchronous fluorescence (SF)<br>imaging   | Highly efficient  | It is a weekly emitting component.  | Se: 82-97%        | 144  |

Raman spectra of 21 suspected non-melanoma skin cancers in 19 subjects with matched normal skin spectra were collected to analyse the pathological condition. Small distinctive bands corresponding to specified Raman spectra of lipids and proteins are used to distinguish the skin lesions. Raman Spectra of various compounds can be analysed by using the partial least regression and discriminate analysis. <sup>123</sup> Raman spectroscopy plays a major role in the study of static and dynamic properties

of the biologically significant molecule in solution, living cells and cell culture *etc.* The contribution of various bio-compounds such as lipids and proteins in the tissue can be estimated by providing a linear least square fitting model, to analysis the skin cancer in the tissue regions. <sup>119</sup> Raman spectroscopy can also be used as a developmental tool in medical diagnosis. By shifting the excitation energy of Raman spectroscopy from the visible to NIR regions, the fluorescence components present within the

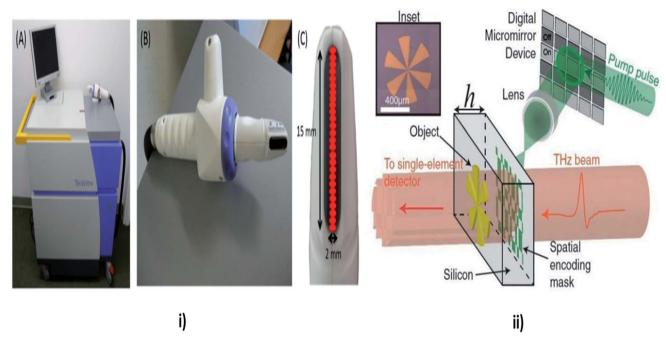

Fig. 11 Tetrahertz Spectroscopy. In this technique the properties of matters are probed with short pulses of THz radiations. In the above image (i) showing TPI handheld probe system, (A) main unit with computer monitor, handheld imaging probe and black umbilical cord (visible on the right), (B) close up of the handheld imaging probe, (C) close up of the head of the imaging probe showing the black quartz window. The probe scans an area of  $15 \times 2$  mm, and acquires data from 26 pixels (red), reproduced under CC license from ref. 156; and (ii) showing the THz mechanism, reproduced under CC license from ref. 157.

normal cells can be minimized. The software tools have been developed to interpret the spectra of the tissue to diagnose the affected areas of the tissues regions.<sup>124</sup> Cluster analysis plays a significant role in the classification of Raman spectra of malignant tumours from normal cells.<sup>125</sup> Latest updates on Raman spectroscopy techniques for skin cancer diagnosis are summed in Table 5.

#### Fluorescence spectroscopy

Fluorescence spectroscopy is electromagnetic spectroscopy also known as fluorometry or spectrofluorometry that analyses the fluorescence from the sample. The light source used in this technique excites the electrons in the molecules, and the fluorescence is analyzed from the samples as shown in Fig. 10. This method has been employed in many biological, biochemical and environmental applications. Laser-induced fluorescence spectroscopy is used to detect the skin cancer by *in vivo* methods.

A study was conducted by E. Borisova and his team on fluorescence spectroscopy; they noticed that excitation spectrum are usually identical to the absorption spectrum, as the fluorescence intensity is directly proportional to the absorption. The non-melanoma skin cancer can be diagnosed by the fluorescence polarization imaging technique, in which the tunable monochromatic light source along with CCD camera is employed to detect the tumour cells. As a result, two fluorophores were retained in tumours. Hyperspectral fluorescence is the one of the technique used to diagnosis the skin cancer in which the two ultrafast lasers were used operating at the

wavelength of 355 nm that excites the auto-fluorescence between the bio-molecules that resides in the skin tissue. 134 Auto-fluorescence technique is used to capture the images of the pigmented skin lesions, in which both the fluorescence and reflectance were studied.135 The excitation source used in this method is fibre coupled laser operated at the wavelength of 785 nm and the illumination of a light source is filtered by bandpass filter in order to acquire the fluorescence imaging and the reflectance imaging were obtained by the selection of components of the long pass filter. Auto-fluorescence technique is used to select the sampling points for the Raman spectroscopy, based on that the classification of various skin lesions was performed. 136 Fluorescence spectroscopy is used to determine the distribution of biological substances by employing the fluorescent agent.137 The excitation source that causes fluorescence has been integrated with fiber optic probes to examine the tissue and it was recorded by using spectrograph. Fluorescence spectroscopy technique can also be used to classify the benign from malignant tumors with the help of fluorescence spectra by in vivo method. As a result, the normal tissues were found to be the wavelength of 440 nm and the non-melanoma tissues were found to be at the wavelength of 436 nm.138 Fluorescence spectroscopy has the ability to distinguish the cancerous cells from the non-cancerous cells.139 The monochromatic radiation is used as an excitation source at the wavelength of 300 nm. From the tissue two sets of fluorescence were emitted at the wavelength of 340 nm and 440 nm. The difference in intensity between the two fluorescence will decide whether the tissue is a malignant or a benign tumour. 140

Table 7 Recent reports on Tetrahertz spectroscopy for skin cancer diagnosis

| S. no. | Signal used      | Description   | Merits  | Demerits   | Ref. |
|--------|------------------|---|---|--|------|
| 1      | 0.1 to 2.5 THz   | Dielectric properties of the human<br>skin is analysed to differentiate the<br>normal cell from abnormal cells                              | Acts as on effective tool to diagnose the skin neoplasm   | Longer acquisition time                                | 147  |
| 2      | 14 THz           | Monte Carlo simulation and Mueller<br>matrices are used to diagnosis the<br>skin cancer based upon the<br>polarization property of the skin | Sensitivity is high   | Injection of nano particles is required                | 148  |
| 3      | 0.1-10 THz       | Applied in the field of bio molecules of the cells and tissues  | Cutting edge technology is addressed  | It uses less lens array which results in less accuracy | 154  |
| 4      | 0.1-2.5 THz      | Involves the detection of tumours for skin cancer diagnosis   | Sensing application can be done easily  | It requires less lens array                            | 155  |
| 5      | 0.3-4.3 THz      | Used to image the neo plastic and the non-neo plastic colon tissue  | Resolution is high  | _  | 149  |
| 6      | 0.1–1.1 THz      | Plasmonic photoconductive antenna<br>uses the T wave to diagnose the skin<br>cancer in both electrical and optical<br>methods               | Plasmonic photoconductive<br>antenna element are available<br>in single component with<br>optical frequency | Cost is high   | 150  |
| 7      | 0.1-2.7 THz      | Using the TPI technique the contrast<br>between normal and tumour cells can<br>be examined by time domain and<br>frequency domain analysis  | It requires only minimum impulse function   | Consume more time                                      | 146  |
| 8      | 76 MHz           | High sensitive of THz detection of<br>nanoparticles can be provided by<br>plasmonic photoconductive antenna                                 | High resolution   | High cost  | 151  |
| 9      | 4.2 THz          | The biological tissue can be visualized by integrating the IR camera with the IR detector by exposing the human skin 4.2 THz                | High resolution   | Very expensive   | 152  |
| 10     | 1.39–1.63<br>THz | The contrast between the normal and cancerous cells are demonstrated using THz imaging technique  | Easily differentiate the cells  | Consume more time                                      | 153  |

PDD of doubtful skin lesions relies on the fluorescent properties of an exogenous drug or endogenous compound in response to a light source. Topical agents are utilized to stimulate the reproduction of endogenous photosensitizers that produce a photodynamic effect when exposed to the light of specific wavelengths and energy. Photodynamic therapy (PDT) is the combination of absorption light and the

photosensitizer.<sup>141</sup> This technique also helps prior to surgery to detect the cancerous cells by using the photosensitizer. Fluorescence spectroscopy is performed on the tissues by using the photo sensitizer.<sup>142</sup> Non-melanoma skin cancer can be diagnosed by fluorescence spectroscopy by both *in vivo* and *ex vivo* method. Auto-fluorescence is used to detect the presence of an abnormality in malignancy. The fluorescence intensity of

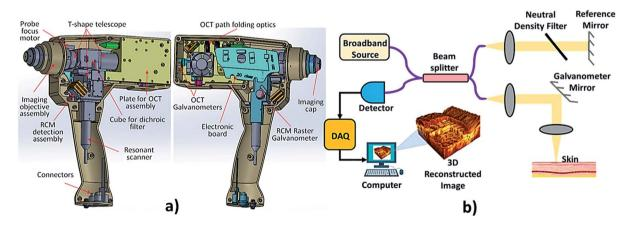

Fig. 12 Optical coherence tomography. In the above image (a) showing a hand held OCT device, reproduced under CC license from ref. 176 and (b) showing the OCT mechanism.

Table 8 Recent reports on OCT techniques for skin cancer diagnosis

| S. no. | Signal used           | Description  | Merits  | Demerits  | Acc, Se, Sp | Ref. |
|--------|-----------------------|--|---|---|-------------|------|
| 1      | 830 nm                | With the help of fiber optic interferometer which releases a femtosecond pulses and coherent heterodyne detection to attain 130 dB dynamic range and time gating is performed to attain the image. Time gating is performed with the scattering medium   | Monochromatic and coherent in nature  | Cost is high  | _           | 161  |
| 2      | 830 nm                | A compactible OCT system is presented which uses fiber interferometer with integrated longitudinal scanning of tissue. The dynamic range 60 dB allows observing structure of human skin <i>in vivo</i> up to 1.5 mm in depth   | Non-contact method  | Consumes more time to analyse the structure   | _           | 162  |
| 3      | 10 MHz                | A slow-scan CCD-camera is able to detect very little numbers of photons. First measurements were made on models consisting of very small glass spheres embedded in polyester resin. It was possible to prove coherent photons from a depth of 2 mm   | Accuracy is high in<br>the obtained image                                       | Consumes time since the measurement is performed with little number of photons so the field of view is less | _           | 163  |
| 4      | 830 nm                | Based on the principle of low-coherence interferometry, cross-sectional images of the human skin can be obtained <i>in vivo</i> with a high spatial resolution of about 15 µm  | <i>In vivo</i> investigation of pharmacologic effects                           | Detection depth is much lower   | _           | 164  |
| 5      | 830 nm and<br>1285 nm | The effects of both instrumentation parameters and the dynamic characteristics of living tissue on image contrast and resolution and on speckle reduction are discussed. Both theoretical predictions and experimental results in human skin imaging show that longer wavelength can minimize the influence of multiple scattering on image contrast and resolution and thus increase the effective penetration depth of OCT | High resolution   | Very expensive  | _           | 165  |
| 6      | 1300 nm               | OCT and ODT system that uses phase information derived from a Hilbert transformation to image blood flow in human skin with fast scanning speed and high velocity sensitivity. This technique decouples spatial resolution and velocity sensitivity in low images and increases imaging speed by more than 2 orders of magnitude   | High scanning speed   | Cost is high  | _           | 166  |
| 7      | 1300 nm               | A review was made on OCT method in<br>a healthy skin, tumor region and<br>inflammatory regions of skin and<br>concluded that because of its non-<br>invasive character, the technique allows<br>monitoring of inflammatory diseases<br>over time easily  | Resolution is high  | Data analysis takes<br>times for<br>investigating<br>various skin disease<br>conditions                     | _           | 167  |
| 8      | 1310 nm               | Here polarization-sensitive OCT images of human skin <i>in vivo</i> , demonstrating the ability of the technique to visualize and quantify the birefringent properties of skin   | Used to determine<br>the polarization<br>properties of the<br>skin in real time | Results show poor categorization  | _           | 168  |
| 9      | 1300 nm               | Study demonstrates the clinical diagnostic potential of MPT/OCT for prescreening relatively to obtain sub-cellular level information of the respective regions.  | System design is simple and high speed image acquisition.                       | Cost is high  | _           | 169  |

Table 8 (Contd.)

| S. no. | Signal used | Description  | Merits   | Demerits   | Acc, Se, Sp                | Ref. |
|--------|-------------|--|--|--|----------------------------|------|
| 10     | 1318 nm     | Deep margins of skin tumors are greatly assessed using OCT. Inflammatory skin diseases can also be detected  | Differentiates<br>premalignant from<br>malignant lesions   | Resolution is low  | Sp: 83–100%,<br>Se: 79–86% | 170  |
| 11     | 1300 nm     | The magnitude of the thermal coefficient of attenuation coefficient is greater in epidermis than in dermis. Thus it can be used to detect the optical attenuation using optical probe with the help of temperature control module  | Can be used as a confirmation technique without physicians | Lack large scale<br>clinical trials  | _                          | 171  |
| 12     | 1305 nm     | While considering OCT base on density<br>of the skin for detecting BCC, normal<br>skin has higher densities whereas the<br>lesion cells have lower densities than the<br>normal skin   | Non-contact<br>approach                                    | It requires much<br>time for imaging   | Se: 79–94%,<br>Sp: 85–96%  | 172  |
| 13     | _           | To determine the margins of BCCs with OCT, prior to MMS (Mohs micrographic surgery), to reduce the number of surgical steps. Scans of the center and entire margin were performed. If parts of the BCC were visible outside the margin, another 2 mm were added and the scan was repeated until the tissue outside the labelling looked tumor free | Stages of MMS were<br>reduced by OCT<br>method             | Expensive set up   | _                          | 173  |
| 14     | 1310 nm     | To perform epithelialization of suction blister lesions by OCT and to find epidermal thickness (ET) easily as the primary outcome from histology test takes time. Results at earlier shows discrimination for neoepithelization but later shows better result  | Fast speed scanning<br>of image                            | This method not<br>able to distinguish<br>blood vessels from<br>dilated lymphatic<br>vessels. 20<br>experienced similar<br>difficulties when<br>evaluating OCT<br>images of normal<br>human skin | _                          | 174  |
| 15     | 1300 nm     | Combining OCT and optoacoustic modalities to provide precise tumor depth determination also with Raman spectroscopy to determine the tumor depth, volumetric imaging. Results found penetration depth is high in optoacoustic method   | High resolution  | Consume more time  | _                          | 175  |

dermal collagen is generally lower in tumour than in the normal tissues. <sup>143</sup> Synchronous fluorescence method with time-resolved fluorescence technique can also be used for this applications. <sup>144</sup> Modern reports on fluorescence spectroscopy methods for skin cancer diagnosis are summarised in Table 6.

#### **Tetrahertz spectroscopy**

Tetrahertz (THz) spectroscopy as shown in Fig. 11 comes under the spectroscopy technique which is used to detect and controls the properties of matter with the electromagnetic domain that are in the frequency range between a few hundred GHz to several THz. It is an imaging technique, which is used to detect the epithelial cancers. Time domain analysis is used to differentiate between diseased and healthy tissues, which are significant statistically. The location of a tumour is well

correlated and increased in terahertz absorption. Diagnosis of skin cancer using frequency domain analysis in terahertz spectroscopy is by using *in vitro* techniques and by using tetrahertz pulsed imaging (TPI). Then data manipulation is done to determine the spectral information which is related to depth. <sup>146</sup>

The pulsed THz spectrometry is used to analyse the dielectric properties of the human skin. 147 Using this technique, the contrast between the BCC and normal healthy skin was found. The THz material parameter can encounter the dysplastic and non-dysplastic nevi pigmentation and it was compared with the normal healthy skin. A skin tissue model has been developed for the THz wavelength and has been estimated for a Monte Carlo simulation of the polarized light and scattering. The studies were made based upon the Mueller matrices in order to diagnosis the skin cancer. 148 In accordance with the novel optic

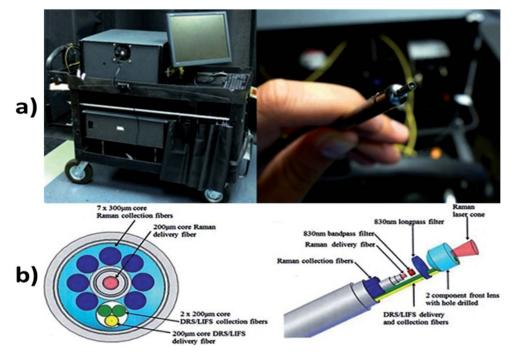

Fig. 13 Multi-modal spectroscopy. In image (a) showing the setup of MMS and hand held probe and (b) showing exploded view with optical elements such as the filters and front lens identified along with the collection and delivery fibers for all three modalities. Reprinted from ref. 193 with the permission of AIP publishing

system, it is used to capture the images of the neoplastic and the non-neoplastic colon tissue with close to the wavelength limited spatial resolution at the spatial resolution of 584 GHz frequency were employed to study the carcinoma tissues. 149 THz technology plays an important role in medical diagnosis.

T waves also extends its application in both electrical and optical method to diagnose the skin cancer by means of plamonic photoconductive antenna of high sensitivity. 150,151 THz spectroscopy also used to analyse the biological tissues by integrating the IR camera with IR detector. 152 Using the THz imaging at the range of 1.39-1.63 THz the non-cancerous and cancerous cells can be differentiated. 153 It also extended its application in the domain of biomedical which ranges from the bio-molecules includes lipids, proteins, amino acids to cells and tissues.154 It is used in sensing applications, involves detection of concealed objects, explosive detection of identifications, space exploration and THz cancer detections. 155 Contemporary updates on THz spectroscopy approaches for skin cancer diagnosis are compiled in Table 7.

#### Optical coherence tomography

The backscattering of near-infrared light by tissue is measured by the technique called optical coherence tomography (OCT) shown in Fig. 12. OCT is a non-invasive method that allows 2 or 3-dimensional cross-sectional visualization of the microstructural morphology of tissues.<sup>158</sup> It provides better depth resolved image than ultrasound imaging. OCT is an in vivo technique which works on the principle of interference (Michelson interferometry) of infrared radiation and living tissues which is the

major reason for high resolution. The interferometer in an OCT scanner splits a broadband source field into a reference field and sample field. The sample field focuses through the scanning optics and the objective lens to some point below the surface of the tissue. The back scattered beam from the tissue combines with the reflected beam from the reference mirror, forming an interference pattern which is detected by the photodetector. 159 Structures of normal skin, including the epidermis, dermo-epidermal junction, dermis, hair follicles, blood vessels and sweat ducts can be clearly visualized by this method. This technique allows the differentiation between the benign and malignant epithelial tissue by the qualitative and quantitative assessment of OCT images. It enables the optical biopsy of epithelial lesions. 160

A report was made by Michael R. Hee, Joseph A. Izatt, Joseph M. Jacobson, James G. Fujimoto, and Eric A. Swanson, who made a significant finding on OCT by introducing a transilluminance property in femtosecond laser.<sup>161</sup> Famous authors Alexander M. Sergeev and Valentin M. Gelikonov found that longitudinal scanning of human tissue has good accuracy comparing to transverse scanning.162 Authors also used CCD camera to detect the photons but failed in showing the wider field of view.163 Cross-sectional image of human skin is obtained with higher accuracy.164 It has been proved that longer wavelength can minimize the influence of multiple scattering on image contrast and resolution; thus increase the effective penetration depth of OCT.165 Combination of both OCT and optical Doppler tomography (ODT) shows better results in scanning speed of acquiring the image.166 Even for detecting the inflammation on the skin, lesions on the skin and other

Table 9 Recent reports on multispectral imaging technique for skin cancer diagnosis

| S. no. | Signal used                       | Description  | Merits  | Demerits  | Acc, Se, Sp         | Ref. |
|--------|-----------------------------------|--|---|---|---------------------|------|
| 1      | 430–950 nm                        | In this technique the skin tissue are<br>characterized by texture, asymmetry,<br>blotchiness and boarder   | Easily differentiate the malignant and benign tumors  | High cost   | Se: 100%, Sp: 97%   | 181  |
| 2      | 430–950 nm                        | The images of the moles are collected using charge coupled camera and the classifications of tumors are made by spatial gray co-occurrence matrix                  | Have high potential to classify the skin cancer   | Texture information is needed                                     | _                   | 182  |
| 3      | 483–950 nm                        | The skin lesions were imaged by <i>in vivo</i> imaging system operated at the wavelength between 483 nm and 959 nm at the equal wavelength intervals               | High sensitivity  | Classifier is required.   | Se: 80.4% Sp: 75.6% | 183  |
| 4      | 483–951 nm                        | The pigmented lesions are categorized by automatic segmentation algorithm  | Applicable only for non-<br>melanoma skin cancer  | Cost is high  | Acc: 97.1%          | 184  |
| 5      | 405–910 nm                        | In this method, the 2-dimensional<br>and 3-dimensional images were<br>analyzed at the wavelength ranges<br>from visible to infrared spectrum                       | High resolution   | Only for the particular wavelength results were optimum           | _                   | 185  |
| 6      | 510–610 nm                        | In this method, the multispectral<br>nevoscope trans illumination<br>technique is used to compare the<br>radiometric measurement of<br>malignant and benign tumors | Differentiate the<br>malignant and benign<br>tumor  | Vascular depth of the<br>skin is hard to interpret                | _                   | 186  |
| 7      | 450–950 nm                        | Using the multi spectral camera the images of the skin lesions were captured and analyzed based upon the spectral ranges   | Novel image processing<br>algorithm to<br>differentiate of<br>melanoma from<br>pigmented nevi | High cost   | _                   | 187  |
| 8      | 450–950 nm                        | The clinical trials were made on 266 pigmented lesions and 49 vascular lesions. The software system was used to mapping the skin chromophores                      | High clinical information from the image  | Various algorithms are<br>required for mapping<br>process         | _                   | 188  |
| 9      | 450–950 nm                        | The melanoma images were analyzed<br>based upon the melanin index and<br>erythema index  | High resolution images are obtained   | Cost of instrumentation set up is high                            | _                   | 189  |
| 10     | 400–720 nm<br>and 650–<br>1100 nm | MSDLA device is used to determine whether the biopsy is required or not  | High resolution   | High cost   | Se: 94%             | 190  |
| 11     | 400–720 nm<br>and 650–<br>1100 nm | The six layered skin model was made to analyze the optical parameters  | Accuracy level is high.   | Doesn't classify the<br>melanoma and non-<br>melanoma skin cancer | _                   | 191  |
| 12     | 414–995 nm                        | The skin cancer can be detected<br>based on the spectral parameters<br>which involve the reflectance and the<br>color of skin lesions                              | High quality  | High cost   | Se: 93%, Sp: 54%    | 192  |

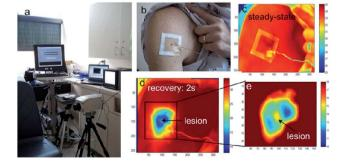

Fig. 14 (a) The infrared imaging system, (b) photograph of the body surface area with a cluster of pigmented lesions, (c) reference infrared image of the region at ambient temperature, (d) the same area after cooling and (e) magnified section of the melanoma lesion and surroundings. Reproduced under CC license from ref. 19.



Fig. 15 sKan device. This device detects skin cancer using thermal images that are obtained from affected areas of the skin surface using thermistors. Reproduced from ref. <sup>202</sup>.

Table 10 Recent reports on thermography based techniques for skin cancer diagnosis

| S. no | Device used  | Description  | Merits  | Demerits  | Acc, Se, Sp  | Ref. |
|-------|--|--|---|---|--|------|
| 1     | Image sensing device<br>340–380 nm                   | Using image sensing device illumination of ultraviolet light in the wavelength range of 340–380 nm, fluorescence property of the different skin anomalies were detected  | Real time recording<br>can be done and<br>non-invasive              | Highly expensive  | _  | 205  |
| 2     | Infrared camera                                      | Infrared imaging takes place in<br>different region of the tissues, which<br>is caused due to micro calcification or<br>calcification in the benign lesion   | High resolution   | Skin temperature<br>varies for external<br>noise that affects the<br>result       | _  | 206  |
| 3     | Infrared thermometer                                 | Thermal sensor that detect the affected area in a thermal map and calibrated using the processor (30) and corresponding output signals taken over a predetermined range of ambient temperatures  | High resolution   | Cost is high  | _  | 207  |
| Į     | Infrared detectors                                   | Temperature distribution of the body<br>surface is performed using infrared<br>thermography which produces<br>thermogram that further used for<br>diagnosing procedure   | High resolution   | Emission from other<br>surfaces affects the<br>measurement<br>accuracy            | _  | 208  |
| 5     | Amber radiance 1 T IR camera                         | Differentiation of melanoma and benign cutaneous lesions is performed using infrared thermography and found the sensitivity and specificity for different depths of the lesion   | Real time recording<br>and non-invasive                             | Need optimal<br>instrumentation<br>setup  | Se: 39% Sp:<br>100%<br>(0–5 mm<br>lesions), Se:<br>58% Sp: 98%<br>(lesions >5–<br>15 mm), Se:<br>95%<br>Sp: 100%<br>(lesions >15–<br>30 mm), Se:<br>78% Sp: 89%<br>(lesions<br>>30 mm) | 209  |
| 5     | Infrared thermal<br>camera operated at<br>3 μm −5 μm | Thermal responses for healthy and<br>malignant tissue were compared and<br>concluded that increased metabolic<br>activity of melanoma lesion can be<br>detected using infrared imaging   | High resolution   | Camera has only 2% of accuracy  | _ ′  | 19   |
| 7     | Infrared thermal<br>camera operated at<br>14 000 nm  | Symptoms of illness are detected using embedded devices which can be in the form of watch, glass, camera <i>etc.</i> Communication interface is attached to the embedded device so that the captured data is transferred into the local server of the hospital or other healthcare station | Automatically the captured data's are transmitted.                  | Cost is high.   | _  | 203  |
| 3     | Infrared camera                                      | Thermal imaging for early stage<br>detection of cutaneous melanoma is<br>performed and resulting surface<br>temperature oscillations were<br>recorded using infrared camera  | Real time recording   | Lower rate<br>transmission  | _  | 210  |
|       | Electrochemical sensor, optical sensor               | Biosensors are used to detect specific<br>biological analyze later by converting<br>a biological entity into an electrical<br>signal and analyzed. Biosensor has<br>vast potential in detecting the cancer<br>cells  | Have more<br>resolution<br>comparing to other<br>application sensor | Specific chemical<br>analyzer is random<br>in nature so difficult<br>to interpret | _  | 201  |
| 10    | Nd:YAG laser at 532 nm                               | The imaging sensor is use to capture the affected area which has 7.4 µm pixel pitch, composed of 1000 by 1000 imaging elements with a nanowire optical filter  | The signal to noise ratio is high and consume less power            | Cost is high since<br>nanowire<br>fabrication is<br>implemented                   | _  | 204  |

Table 10 (Contd.)

| S. no | Device used   | Description   | Merits   | Demerits   | Acc, Se, Sp | Ref. |
|-------|---|---|--|--|-------------|------|
| 11    | Anon contact IR<br>temperature sensor<br>at 8–14 μm | The emitted IR range extends from<br>800 nm to few hundred micrometers<br>which are detected for the<br>temperature variation   | Mapping of<br>temperature<br>variation is perfect  | Resolution is less   | _           | 211  |
| 12    | Infrared detectors                                  | The surface the sample is sensed with the small change in the motion. This motion is detected by bending of cantilever in the sensor system. Such system provides information about the position of the subject and the temperature value during displacement | Nanoparticles are<br>synthesized in the<br>sensor which makes<br>the accuracy to be<br>good  | Cost is high   | _           | 212  |
| 13    | IR absorbance sensor at<br>3300 nm and 3570 nm      | Infrared absorbance sensor used to<br>detect the malignant cells in the<br>biopsy. It takes 8 seconds to identify<br>whether it is tumor or normal cell   | This sensor is used<br>in diagnosing the<br>melanoma during<br>histopathological<br>analysis and also<br>decreases the wrong<br>interpretation | Supports shorter<br>range and its<br>performance<br>degrade with longer<br>distances | _           | 213  |

infection over skin apart from tumour detection can also be performed by OCT. 167 Heterogeneous property of tissue shows that collagen level in tissue can also rate the tumor growth.168 Later researchers like Aneesh Alex, Jessika Weingast and Martin Weinigel, reported that the combination of multi photon tomography (MPT) and OCT showed better resolution and high penetration depth.<sup>169</sup> To overcome the conflicts in differentiating the non-tumour and tumour, deep margins are detected in the region of interest using the OCT.<sup>170</sup> Increased thermal property of tissue shows various dysfunction of metabolic activity. The epidermal region shows higher thermal coefficient in the cancer patient.171 Also, the density of normal skin and tumour occurred in the skin varies.<sup>172</sup> OCT reduces the Mohs micrographic surgery.<sup>173</sup> Measurement of epithelial density can also be performed by OCT directly. 174 Currently; precise tumour depth is performed by three methods combination namely, OCT, optoacoustic and Raman spectroscopy which shows the better results.175 Recent updates on OCT approaches for skin cancer diagnosis are compiled in Table 8.

#### Multispectral imaging technique

In multi-modal spectroscopy (MMS) or multispectral imaging, various linear polarizers of different wavelengths are used. The spectral and spatial information of the samples are simultaneously recorded by the multispectral image spectrometer, in which the acquired images from a monochrome camera is processed using spectral and polarization filtering that provides high contrasting images which is useful in identifying the pathological and morphological features of the suspicious skin lesions. 177-179 Refer to Fig. 13 shows the multimodal spectroscopy setup for skin cancer diagnosis. The report was made by Hagen Nathan, Kudenov Michael on multispectral imaging based on spectral bands. In this, the image analysis is done automatically and pattern recognition is used to identify lesions

which in turns help in further biopsy. It plays an important role in the diagnosis of skin cancer by considering the parameters such as texture, asymmetry, border irregularities *etc.* <sup>180</sup> The images are obtained from the affected regions of the skin using the charge coupled camera along with eight narrow band filters ranging from 450 nm to 800 nm at the interval of 50 nm. <sup>181</sup> The features are extracted from the image using the principal components analysis. The characterizations of malignant and benign tumors are separated by spatial gray level co-occurrence matrix. <sup>182</sup>

Multispectral imaging technique includes in vivo methods in which the images were analyzed at the wavelength between 483 nm and 950 nm at equal wavelength intervals. 183 Multispectral imaging employs the automated diagnosis of skin cancer using the neural network classifier. The neural network has the ability to discriminate the malignant and benign tumor with the sensitivity of 80.4%. In the multispectral imaging system, the pigmented skin lesions are separated by using the automatic segmentation algorithm.184 Usually, in multispectral imaging technique, the images of the skin lesions are analyzed as 2-dimensional and 3-dimensional images at the wavelength range from visible to the infrared spectrum. 185 Multispectral imaging technique facilitates the analysis of skin lesions, vascular depth and sub-cellular pigmentations.76 It uses the radiometric measurement to analysis the malignant and benign tumors.186 A multispectral imaging technique employs the multispectral camera to capture the skin lesions images. The images are analyzed based on the spectral ranges between 450 nm to 950 nm which is used to discriminate the melanoma from nevus cells.187 The self-developed software is used in multispectral imaging technique to analyze the skin chromophores which is a non-contact method. 188 Multispectral imaging method finds its applications in the detection of melanoma skin cancer by considering the parameters such as melanin

Table 11 Recent reports on electrical bio-impedance techniques for skin cancer diagnosis

| S. no. | Signal used                               | Description   | Merits   | Demerits   | Acc, Se, Sp   | Ref. |
|--------|---|---|--|--|---|------|
| 1      | 1 kHz to 1<br>MHz                         | Used to distinguish BCC from benign<br>lesions based on magnitude, phase,<br>real part and imaginary part of the<br>impedance calculated  | It provides the rapid differentiation of tumors  | High cost  | Se: 90%, Sp: 50%  | 217  |
| 2      | 2 MHz with<br>a sampling<br>rate of 50 Hz | To determine the state of accuracy to distinguish benign from malignant lesions by measuring with electrical impedance  | Reflects morphological<br>changes when there is<br>a growth in tumor cells                           | This method is not applicable for humans   | Se: 92%, Sp: 67%  | 219  |
| 3      | 1 kHz and<br>1000 kHz                     | Distinguishes the skin cancer from<br>the benign lesions using multi-<br>frequency impedance spectra  | The result obtained is<br>better accurate than<br>conventional methods                               | Distinguishing the<br>tumors takes more time<br>and false result may<br>also be obtained | Se: 75–87%,<br>Sp: 100%                                 | 220  |
| 4      | 1-1000 kHz                                | Compares the detection of skin cancer by non-invasive probe and micro invasive electrode system, whose surface is furnished with tiny spikes which gets penetrated to the stratum corneum | Electrode system<br>produces better result   | Minimally invasive technique   | Se: 92–96%,<br>Sp: 80–86%                               | 222  |
| 5      | 1 kHz and<br>1 MHz                        | Describes the method for detecting<br>the skin cancer using electric<br>impedance. Electric impedance of the<br>biological system decreases with the<br>increase in frequency             | High resolution  | Multivariate and the impedance is complex  | _   | 218  |
| 6      | 1 kHz to<br>2.5 MHz                       | Accuracy of electrical impedance to<br>classify malignant melanoma from<br>benign tumour by automated<br>classification algorithm   | Accuracy is high   | Various algorithm is<br>needed for<br>classification of skin<br>cancer                   | Se: 95%, Sp: 49%  | 221  |
| 7      | 1–100 kHz                                 | Non-invasive approach for detecting<br>the presence of skin lesions by<br>measuring the impedance change  | Low cost and portable  | Electrodes are used<br>which cause<br>discomforts  | _   | 18   |
| 8      | 1 kHz to<br>2.5 MHz                       | EIS algorithm is used on lesions to<br>differentiate normal skin from the<br>abnormal lesions   | High resolution  | Experienced physician is required  | Se: 100% (non-<br>melanoma cancer)                      | 224  |
| 9      | 1 kHz to<br>2.5 MHz                       | 1300 lesions were collected from<br>multi centre and examined by EIS at 1<br>kHz to 2.5 MHz in order to<br>differentiate the melanoma from non-<br>melanoma cancer                        | Classification is easy   | High cost  | Se: 98.1%<br>(melanoma),<br>Se: 100% (non-<br>melanoma) | 225  |
| 10     | 20 kHz to<br>1 MHz                        | Portable bio-impedance system is used to diagnose the skin cancer based upon the magnitude ratio and phase detection method.  | Act as a great tool for<br>monitoring the<br>physiological<br>conditions of the<br>biological system | High cost  | _   | 226  |

index and erythema index.<sup>189</sup> It also provides the decision of undergoing biopsy from the pigmented lesion using multispectral digital skin lesion analysis (MSDSLA) device.<sup>190</sup> Multispectral imaging technique enhances the diagnosis by analyzing the vascular depth of the skin lesion.<sup>191</sup> The vascular depth can be interpreted with the help of 6 layered skin models. Reported the multispectral imaging techniques combined with 3-dimensional imaging sensor to detect the skin cancer.<sup>192</sup> Contemporary reports on MMS methods for skin cancer diagnosis are summarised in Table 9.

#### Thermography

Infrared radiation is emitted by every object which possesses the temperature absolute zero point.<sup>194</sup> The thermal imager determines the temperature of the object's surface based on the intensity of infrared radiation making it visible to the human eye with the thermal image. This process is referred as thermography. Thermal imager translates the wavelength from the infrared to the wavelength which is visible to human eye as shown in Fig. 14.<sup>195</sup> This is the principle which is used to detect the skin cancer using thermography.<sup>196</sup> Thermography has been employed in medicine for various applications.<sup>197</sup> However, thermography overcomes all the shortcomings that other methods had.

A study performed by Cila Herman<sup>198</sup> found a significant finding on recently introduced quantitative dynamic infrared system QUAINT which measures differences in the infrared emission between healthy tissue and lesion during the thermal

EIT Electrodes

Phone

Microchip

Fig. 16 Electrical bio-impedance measurement setup. In the above image shown (i) Nevisense device including hand piece and touch screen monitor. (Courtesy of SciBase, Stockholm, Sweden; with permission); (ii) Electrical impedance mammograph meik, reproduced under CC license from ref. 227; (iii) Smart phone based diagnosis using EIT patch.

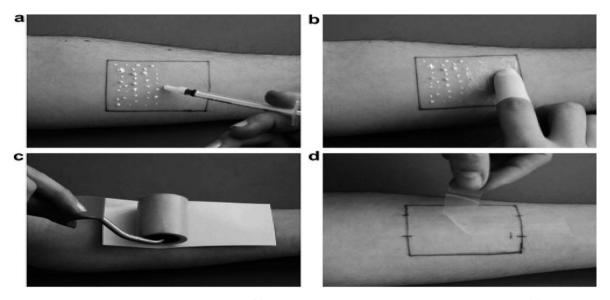

Fig. 17 Tape stripping technique. Method of tape stripping (a) application of the formulation on a marked skin area; (b) homogeneous distribution; (c) the adhesive tape is pressed with a roller on the skin, an empty sheet of paper avoids the transfer of the formulation onto the back side of the tape; (d) removal of the tape. Reprinted from ref. 228, with permission from Elsevier.

recovery process after removal of cooling stress. Thermistors, thermocouple and other advanced sensors are used to detect the variation in temperature. The rise in temperature is a significant symptom in the skin cancer patient. Nano type sensors are involved in detecting the changes in the biological analyses and the obtained information is processed to the local server in the hospital which is directed to the medical professionals in the hospital. Prateek Mathur *et al.* studied on temperature variation of thermal images obtained from skin cancer patient and introduced a device named sKan as shown in Fig. 15. It is a new technique which maps the affected area with the help of sensor and monitors the patient's stage in the skin cancer. This is achieved by having a template of temperature values on which the obtained value is mapped and the data

are sent to the doctor for the analysis.  $^{201}$  Viktor Gruev *et al.* made a report on an imaging sensor capable of recording the optical properties of partially polarized light by monolithically integrating aluminium nanowire optical filters with a CCD imaging array. The imaging sensor consists of 1000 by 1000 imaging elements with 7.4  $\mu$ m pixel pitch. The polarization imaging sensor captures intensity, angle, and degree of linear polarization in the visible spectrum.  $^{204}$  Current updates on thermography techniques for skin cancer diagnosis are presented in Table 10.

#### Electrical bio-impedance

The living cells membrane act as an electrochemical membrane, which is a semi-permeable membrane allows only

Table 12 Recent reports on tape stripping methods

| S. no | Description  | Merits   | Demerits   | Acc, Se, Sp             | Ref. |
|-------|--|--|--|-------------------------|------|
| 1     | mRNA from the cells attached<br>with tapes are collected for gene<br>investigation towards the<br>differentiation of melanoma and<br>non-melanoma  | Rapid and easy to perform  | Test results need large<br>genetic profile for<br>differentiation process  | Se: 69%, Sp: 75%        | 90   |
| 2     | Cells from the stratum corneum is<br>taken by means of tape stripping<br>and detects the melanoma from<br>nevi   | Less resource consumption procedure  | Produce itching effect after<br>the procedure  | Se: 100%,<br>Sp: 88%    | 229  |
| 3     | Different non-invasive techniques involved in detecting melanoma in which tape stripping act as excellent clinical information provider for melanoma detection using mRNA profiles   | Easy procedure to perform  | Investigation needs large<br>set gene profile datasets   | _                       | 230  |
| 4     | The best condition for tape stripping procedure was validated through the evaluation of the distribution of corneocytes, mass of stratum corneum (SC) removed and amount of protein removed using finger pressure, a 2 kg weight and a roller              | Cost is less   | Not used clinically due to conflicts in testing results  | _                       | 232  |
| 5     | RNA from the stratum corneum is<br>isolated to give 312 gene<br>expressions for the detection of<br>melanoma   | Rapid and convenient<br>method and patient<br>friendly   | Lack of standardized<br>protocol and<br>heterogeneous sampling   | Se: 100%,<br>Sp: 88%    | 233  |
| 6     | Differentiation between lentigo maligna and lentigo maligna melanoma from solar lentigo, which is sometimes difficult with histology is easily performed by the extracted genetic information  | Sensitive and specific for<br>melanoma and can be able<br>to detect genomic changes<br>before morphological<br>changes appear            | Only few studies are<br>available to prove the<br>accuracy, sensitivity and<br>specificity features of this<br>technique | Se: 100%,<br>Sp: 88%    | 234  |
| 7     | RNA isolation, RNA amplification<br>and array hybridization were<br>performed to differentiate<br>melanoma from dysplastic nevi  | Accurate results are obtained at the preliminary stage of the tests  | Need extra 15 to 20<br>melanoma sample for<br>robust operation which<br>causes local irritation to<br>the patient        | Acc: 100%               | 235  |
| 8     | RNA extraction, synthesis of cDNA, probe labelling, array hybridization, quantitation of hybridization signals, reverse transcription polymerase chain reaction (RT-PCR), confirmation of markers were performed to differentiate the types of skin cancer | Earlier diagnosis of<br>melanoma is performed  | Can be performed only<br>when the extracted<br>particles are frozen deeply   | _                       | 236  |
| 9     | One hundred and fifty pigmented lesions were tested using tape stripping toluidine blue (TSTB) method in the diagnosis of malignant melanoma and found the sensitivity and specificity   | Early detection of<br>malignant melanoma is<br>performed in addition with<br>ABCDE rule  | This investigation takes<br>time to collect data   | Se: 68.7%,<br>Sp: 74.5% | 237  |
| 10    | Preliminary investigation was<br>designed to compare the gene<br>expression profiles of melanoma<br>and benign nevi  | Epidermal genetic information retrieval (EGIR) has the potential to identify future biomarkers which would be useful in targeted therapy | Only few studies are<br>available to prove the<br>accuracy level   | Se: 100%,<br>Sp: 88%    | 238  |

Review RSC Advances

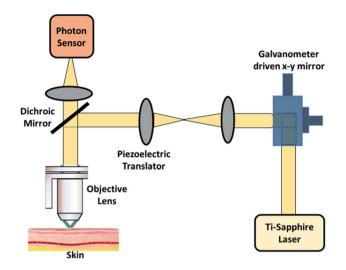

Fig. 18 Multiphoton scanning technique. In the above image shown setup used two-photon excitation that allows imaging of living tissue up to one millimetre in depth.

certain entities to pass through and does not allows the certain size of entities to pass through. The leaky capacitor acts as a semi-permeable membrane. It mainly consists of electrolytes and resistive properties. Biological tissues and cell suspensions have both capacitive and resistive properties. The impedance of biological tissues is highly frequency dependent. They travel in the extracellular due to high capacitance, high-frequency currents. Study of electrical bio-impedance of tumors was done way back in 1980's by Morimoto *et al.*<sup>214,215</sup>

Electrical impedance tomography (EIT)<sup>216</sup> is being used for various biomedical applications. A report given by Beetner D. G. et al. shows the difference in electrical impedance with the frequency range of 1 KHz to 1 MHz for the lesion which has a diameter of 2-15 mm.<sup>217</sup> The measurement was done by using electrodes of a two-point measurement.218 The measurement of electrical impedance shows the morphological changes which relate to the growth of skin cancer lesion.219 The multifrequency impedance spectra are used to detect the electrical bioimpedance for different skin lesions.220,221 The non-invasive probe separates the nevi from BCC with 96% sensitivity and 86% specificity.<sup>222</sup> The impedance is measured by use of impedance spectrometer between 1 kHz and 1 MHz of various types of skin cancers including melanoma. This improves the signal to noise ratio. By applying small alternating voltage and comparing the measured current with voltage, the impedance between two electrodes is measured.218 The change in impedance is used to detect the skin cancer by using the information about cell shape, structure and orientation, integrity of cell membranes, relative properties of intra and extra-cellular fluids and ionic composition. This device consists of the system on chip impedance converter, AD5933, an ultra-low power MCU, MSP430F6638, and electrodes. The electrode used is Ag/AgCl electrodes, which is non-toxic and low cost.18 A smart phone based early cancer detection using EIT patch electrodes has been demonstrated.<sup>223</sup> Electrical impedance spectroscopy (EIS)

algorithm is used in detecting the lesions which have high sensitivity in the detection of malignant melanoma. <sup>224</sup> Electrical impedance helps in differentiating the cancerous cell from non-cancerous cell at the range of 1 KHz to 2.5 MHz. <sup>225</sup> Bio-impedance spectroscopy also available in portable form which is used to monitor the physiological system. <sup>226</sup> Latest progress on electrical bio-impedance approaches for skin cancer diagnosis are compiled in Table 11. Fig. 16 shows the different devices used for electrical bio-impedance measurement.

#### Tape stripping

Tape stripping is the removal stratum corneum layers as demonstrated in Fig. 17. Adhesive tape is used to remove the cell layers of the stratum cornea from the skin area. The number of corneocytes and a considerable amount of penetrated formulation will be present in the tape strips.<sup>228</sup> Tape stripping is also known as Epidermal Genetic Information Retrieval (EGIR).90 The sample cells from the stratum corneum by the use of adhesive tape stripping from which RNA is isolated, amplified and gene expression is noted.229 This adhesive tape has the RNA genetic expression profile which is useful in differentiating melanoma from nevi.230 With the help of 17-gene genomic biomarker, the presence of melanoma is detected from the harvested specimens. This analysis is carried out using ribonuclease protection assay (RPA). This analysis is used to differentiate malignancies on the basis of gene expression profiles. DermTech's Epidermal Genetic Information Retrieval (EGIRTM) uses a custom adhesives film to collect surface skin samples. This method is painless and it can also be virtually applied to the skin surface. Also, this method has 100% sensitivity and 88% of specificity.231,232 It is a rapid and convenient method233 to contrast various changes in the cancerous patients. It also differentiate lentigo maligna melanoma from solar lentigo, which is sometimes difficult with histology.234 This method is widely used as a robust bedside system for subject with numerous dysplastic nevi.235 Can be performed from the extracted RNA only by freezing it up to -80 °C. Only then the frozen sample is treated.236 Early detection can be achieved if tape stripping toluidine blue (TSTB)237 is combined with ABCDE rule. In 2011, Wachsman and colleagues showed that EGIR performed on 202 melanocytic lesions identified 312 genes that were capable of differentiating normal skin, nevi and melanoma.229 Recent progress on tape stripping techniques for skin cancer diagnosis is compiled in Table 12.

#### Multi photon scanning

Multiphoton scanning is also known as two-photon excitation microscopy, non-linear or two-photon laser scanning microscopy which is an alternative to confocal and deconvolution microscopy that provides distinct advantages for three-dimensional imaging. The principle of multiphoton scanning is the nonlinear interactions between photons and matter. Interaction of two photons with the same molecule at the same time occurs in two-photon excitation. This two-photon excitation causes fluorescence. Then, the single photon is required to process the fluorescence of right energy to interact with the

Table 13 Recent reports on multiphoton laser scanning microscopy techniques for skin cancer diagnosis

| . no | Signal used   | Description   | Merits   | Demerits  | Acc         | Ref. |
|------|---|---|--|---|-------------|------|
|      | 730 nm and 960 nm   | Multiphoton excitation microscopy<br>was used to image <i>in vivo</i> human skin<br>auto fluorescence from the surface to<br>a depth of -200 µm   | Deepest layer of the tissue<br>is observed and displayed<br>in a 3D image  | Photo damage<br>occurs  | _           | 242  |
|      | 80 MHz at 780 nm  | Compared the tandem scanning reflected light confocal microscopy and multi-photon excitation microscopy for the observation of human skin <i>in vivo</i> . Both techniques gave similar results from the skin surface to the epidermal-dermal junction  | Excitation can only occur in<br>the focal plane, so out-of-<br>focus bleaching is avoided  | Minimal photo<br>damage occurs                                      | _           | 243  |
|      | 810–850 nm  | Presented that the multiphoton laser-<br>scanning microscope can provide<br>high three dimensional resolution of<br>gene expression and function in<br>deeper regions of tumors   | Lower photo toxicity due to<br>the longer wavelengths  | Cell damage<br>occur due to<br>three-photon<br>excitation           | _           | 244  |
|      | 780 nm  | Intravital epifluorescence microscopy has provided powerful insight into gene expression, tissue pH, tissue pO2, angiogenesis, blood vessel permeability, leukocyte–endothelial interaction, molecular diffusion, convection and binding  | 1. Depth of imaging is increased 2. Projection of three-dimensional structures onto a two-dimensional plane 3. Photo toxicity is reduced | Cost is high  | _           | 245  |
|      | 820 nm  | Major features of aged skin include<br>dryness, flaccidness, wrinkling,<br>multiple, mostly benign neoplasms,<br>signs of chronic UV damage,<br>carcinogenesis, and functional<br>deficiency. Based on collagen and<br>elastin content in the skin, skin aging<br>is defined  | Second harmonic finding correlated with the histological findings in an <i>ex vivo</i> manner  | Movement<br>artefacts occur<br>which affects the<br>resulting image | _           | 246  |
|      | 750 nm and 850 nm   | Pathological and physiological characterization conditions by MPLSM <i>in vivo</i> are performed to investigate and identify skin morphological alterations related to ageing   | Useful for diagnostics of<br>pathological conditions<br>and their differentiation<br>from ageing effects                                 | Consumes time<br>for cellular<br>differentiation                    | _           | 247  |
|      | Femtosecond pulsed<br>laser at 780 nm                     | Describes about the morphologic features of human non-melanoma skin cancer obtained using MPLSM on freshly excised specimens from 14 patients. Emission from the skin was detected in the range of 450–530 nm, corresponding to the auto fluorescence of nicotinamide adenine dinucleotide, NADPH, keratin, elastin, collagen, and melanin, allowing us to visualize the cellular structures within the epidermis and upper dermis of the specimens | Deeper biological tissue<br>can be viewed  | Cost is high  | _           | 248  |
|      | Mode lock at 80 MHz,<br>and tuning range at<br>750–850 nm | Laser radiation in the near infrared spectrum was used to image endogenous fluorophores by multiphoton excitation. Eighty-three melanocytic skin lesions have been investigated. The results showed distinct morphological differences in melanoma compared with melanocytic nevi   | High accuracy  | Cost is high  | Acc:<br>97% | 249  |
|      | Tunable range at 750–<br>850 nm and excited at<br>760 nm  | Comparison of confocal microscopy<br>and multiphoton tomography were<br>performed. Both methods, CLSM and   | Both methods have high resolution and near-real  | It was not<br>possible to use<br>same optical                       | _           | 250  |

Table 13 (Contd.)

| S. no | Signal used                           | Description   | Merits  | Demerits                                      | Acc | Ref. |
|-------|---------------------------------------|---|---|---|-----|------|
| 10    | 532 nm                                | MPT, were found to be suitable for <i>in vivo</i> imaging of superficial skin layers Multimodal imaging, the combination of two-photon excited fluorescence (TPEF), and second  | time acquisition speed of<br>the image<br>Increased reliability | medium for all<br>the methods<br>Cost is high | _   | 251  |
|       |                                       | harmonic generation (SHG), which<br>have high diagnostic potential.<br>Multimodal imaging generates<br>molecular contrast, but to use this<br>technique in clinical practice, the<br>optical signals must be translated<br>into diagnostic relevant information |   |   |     |      |
| 11    | Femtosecond pulsed<br>laser at 780 nm | Demonstrated MPLSM as a diagnostic tool for superficial skin cancers, such as BCC, SCC <i>in situ</i> , and skin. The morphologic features observed in MPLSM images of skin tumors are comparable to traditional histopathology                                 | Imaging depth is increased<br>here                              | Loss of signal<br>occur during<br>focusing    | _   | 252  |

molecule. Excitation is not produced when the two-photon excitation is used through the specimen, as the photon density is adequately high to cause two-photon absorption. Excitation occurs in the focal spot of the microscope. The complete setup is shown in Fig. 18. In particular, two-photon excitation excels at imaging of living cells, especially within intact tissues such as brain slices, embryos, whole organs, and even entire animals. Two-photon excitation microscopy provides great utility for dynamic imaging of living cells in thick specimens, such as intact tissue. The technique does many possible experiments in which conventional imaging cannot be performed. 241

Researchers like Barry R. Masters, Peter T., C. Enrico Gratton, who worked on multiphoton laser scanning microscopy (MPLSM) demonstrated that the power entering the microscope can be controlled by Glan-Thompson polarizer which reduces power dissipation and increases the efficiency.242 In order to find the difference in accuracy for confocal laser scanning microscopy (CLSM) method and multiphoton microscopy, various histological tests were undertaken by Barry et al. and inferred that both methods have similar accuracy.243 However, resolution in terms of three-dimensional gene expressions and depths of tumor are more accurate in MPLSM.244 Later, Timothy P. Padera and colleagues found that epiluminescence property in MPLSM showed the better result in terms of gene expression.245 The major cause of skin cancer is UV rays which makes the skin to lose the collagen and elastin material in the skin are widely affected.246 Morphological altering due to skin aging is investigated by pathological characterization.247 Morphological features in 14 people who are non-melanoma are performed with MPLSM.248 Later 83 person were tested considering the morphological features of non-melanoma and melanoma skin cancer subjects, which showed a major difference and useful in

diagnosis.<sup>249</sup> Further to prove the accuracy of both CLSM and MPLCM in differentiating skin layer tumour, Martin Johannes Koehler and his colleagues performed pathological tests.<sup>250</sup> MPLSM provides high-resolution fluorescence imaging, allowing visualization of cellular and subcellular structures of the epidermis and upper dermis.<sup>251,252</sup> MPLSM based morphologic features of skin cancer images are comparable to traditional histopathology.<sup>252</sup> Latest updates on multiphoton scanning for skin cancer diagnosis are summed in Table 13.

### Conclusion

This article briefly summarizes the techniques which deal with the non-invasive approach towards the detection of skin cancer. The different techniques that use various modalities to diagnose the skin cancer are demonstrated with recent updates. However, every system equally shares the advantages and disadvantages in all aspects. We found that the use of TBP surveillance is must in skin lesions and dysplastic nevi which show the result but these results vary according to the experience of the doctor that lead to misinterpretation in some cases while differentiating BCC and melanoma. Also, the age of onset and frequency at which it should be performed remains unclear. This makes limited data to diagnose. Some studies show that there was no evidence in practicing photography as a screening tool in the United States by the dermatologists; instead, they prefer a dermoscopy. A handheld dermoscope is implemented in dermoscopy that provides at least 10-fold magnification of the skin lesions, and almost all primary cares adopt this mode of diagnosing. And no study reported that the survival of melanoma has increased due to dermoscopy evolution. This is mainly due to the same fact that the result varies according to the experience of physician that makes less trust in

public towards the clinical screening. As far as the reviews from several abstracts, this could be changed by using a combination of both photography and dermoscopy in heterogeneous aspects that resolves all cons of the conventional techniques and provide an accurate result. The efficiency of the results is based on the usage of algorithms, devices, training and practitioner's experience.

Nowadays to avoid false positive results dermatologist use confocal laser scanning microscopy which aid in the assessment of skin lesions by providing high resolution, high sensitivity, high specificity images that are similar to the histopathological images. The only downside of this technique is the high cost that could not be undertaken or affordable by economically backward people. Unlike other techniques, this is unique which is not engaged in comparison with other techniques (dermoscopy) trials to prove the accuracy of results. However, the reported outcomes were mainly focused on the lesion characterizations of CSLM and its test accuracy. Also, imaging modalities like high-frequency sonography, confocal microscopy and OCT have limited availability and are usually found in research units and selected dermatology departments. They are predominantly practiced on an experimental and research basis. Despite their limitations, these high-resolution techniques can give us valuable information on superficial BCC. Nevertheless, awareness of their penetration intricacies must be kept in mind because they may leave cancerous lesions that affect the lower dermis and deeper layers out of their fields of view. Many other modalities like high-frequency ultrasound sonography, PDD, Raman spectroscopy, fluorescence spectroscopy and THz spectroscopy are still in limited practice in case of skin cancer detection. Techniques like thermography which needs optimum instrumentation for the recording purpose and widely affected by the external noise though it provides a thermogram at high resolution. In case of MPLSM, bio-electrical impedance, OCT, tape stripping, multispectral imaging and fully automated computer-based analysis are considered as investigational that need clinical approval in different usage modalities. Also there are not much evidences or trials undertaken to prove the accuracy with conventional histological determination.

#### **Future directions**

The delay of implementing dermoscopy widely in the hospital and other healthcare is due to the lack of training among the physicians. This made an adverse impact in getting such product to the market field. However, usage of higher end resolution camera and instrumentation set up must provide a better result that is indirectly failed to achieve due to insufficient training. Thus proper training, knowledge and experience sharing of practitioners are must for better diagnosis. The use of computer-aided diagnosis in finding the skin lesions could be furtherly enhanced using various pre-processing techniques and segmentation method that would be more informative and satisfying the needs. It is the need for analyzing various attributes and can also be included in dermoscopic techniques so that it is easier to link with computer-aided

analysis. The optical methods like OCT and PDD are still under investigation stages; this could be improved by defining the borders of suspicious lesions particularly in non-melanoma skin cancer and the common skin disorders. Further exploration is required in using the laser for detecting melanoma.

The features of the future systems should be (i) low cost, (ii) compact and portable, (iii) less diagnosis time, (iv) comfortable (no biopsy), (v) high sensitivity and accuracy. Combination of multiple techniques should be explored for high-quality output and accuracy. Clinicians, researchers and practitioners should step forward towards arriving at a standard protocol and knowledge sharing database, thus help in providing better healthcare relating to skin cancer.

### Conflicts of interest

There are no conflicts to declare.

### **Abbreviations**

Acc Accuracy

Basal cell skin cancer **BCC** 

CNN Convolutional neural network

MSOT Multi-spectral optoacoustic tomography

Photodynamic diagnosis

MPT Multi photon tomography OCT Optical coherence tomography ODT Optical doppler tomography PDT Photodynamic therapy PAI Photoacoustic imaging

**RCM** Reflectance confocal microscopy

Res Resolution Sensitivity Se Sp Specificity

PDD

SCC Squamous cell carcinoma

THz Tetrahertz

**TBP** Total body photography Tetrahertz pulsed imaging

# Acknowledgements

PDF scholarship conferred to V. N. by University Malaysia Pahang is gratefully acknowledged.

#### References

- 1 American Academy of Dermatology, www.aad.org.
- 2 G. C. C. Lim, S. Rampal and H. Yahaya, Cancer Incidence in Peninsular Malaysia, 2003-2005: The Third Report of the National Cancer Registry, Malaysia, National Cancer Registry, 2008.
- 3 J. Sng, D. Koh, W. C. Siong and T. B. Choo, J. Am. Acad. Dermatol., 2009, 61, 426-432.
- 4 G. Jemec, Dermatologic ultrasound with clinical and histologic correlations, Springer Science & Business Media, 2013.

- 5 D. Didona, G. Paolino, U. Bottoni and C. Cantisani, *Biomedicines*, 2018, **6**, 6.
- 6 A. I. Rubin, E. H. Chen and D. Ratner, *N. Engl. J. Med.*, 2005, 353, 2262–2269.
- 7 Cancer Stat Facts, *Melanoma of the Skin*, https://seer.cancer.gov/statfacts/html/melan.html, (accessed 28/03/2018, 2018).
- 8 Skin Cancer, https://www.webmd.com/melanoma-skin-cancer/guide/skin-cancer#1, (accessed 02/03/2018, 2018).
- 9 V. Gray-Schopfer, C. Wellbrock and R. Marais, *Nature*, 2007, 445, 851.
- 10 S. Bellew, J. Q. Del Rosso and G. K. Kim, *J. Clin. Aesthet. Dermatol.*, 2009, 2, 34.
- 11 B. Stewart and C. P. Wild, Health, 2017, 496.
- 12 S. K. Parsons, J. A. Chan, W. Y. Winifred, N. Obadan, S. J. Ratichek, J. Lee, S. Sen and S. Ip, *Noninvasive Diagnostic Techniques for the Detection of Skin Cancers*, Comparative Effectiveness Technical Briefs, No. 11, Tufts University Evidence-based Practice Center, Rockville (MD): Agency for Healthcare Research and Quality (US), 2011, report no.: 11-EHC085-EF.
- 13 R. R. Anderson and J. A. Parrish, *J. Invest. Dermatol.*, 1981, 77, 13–19.
- 14 R. R. Alfano, US5042494A, 1991.
- 15 R. Richards-Kortum and E. Sevick-Muraca, *Annu. Rev. Phys. Chem.*, 1996, 47, 555–606.
- 16 C. Fritsch, K. Lang, W. Neuse, T. Ruzicka and P. Lehmann, *Skin Pharmacol. Physiol.*, 1998, 11, 358–373.
- 17 K. Hoffmann, J. Jung, S. El Gammal and P. Altmeyer, *Dermatology*, 1992, **185**, 49–55.
- 18 D. Kamat, A. P. Chavan and P. Patil, *International Journal of Application or Innovation in Engineering & Management*, 2014, 3(2), 92.
- 19 C. Herman and M. P. Cetingul, J. Visualized Exp., 2011, e2679.
- 20 L. T. Dengel, G. R. Petroni, J. Judge, D. Chen, S. T. Acton, A. T. Schroen and C. L. Slingluff, *Int. J. Dermatol.*, 2015, 54, 1250–1254.
- 21 J. F. Altman, S. A. Oliveria, P. J. Christos and A. C. Halpern, *Archives of family medicine*, 2000, **9**, 1022.
- 22 D. L. Phelan, S. A. Oliveria, P. J. Christos, S. W. Dusza and A. C. Halpern, *Oncol. Nurs. Forum*, 2003, 30(6), 1029–1036.
- 23 R. J. Drugge, C. Nguyen, E. D. Drugge, L. Gliga, P. A. Broderick, S. A. McClain and C. C. Brown, *Dermatol. Online J.*, 2009, 15, 1.
- 24 N. E. Feit, S. W. Dusza and A. A. Marghoob, *Br. J. Dermatol.*, 2004, **150**, 706–714.
- 25 M. Rajab, M. Woolfson and S. Morgan, *Comput. Med. Imag. Grap.*, 2004, 28, 61–68.
- 26 S. Jain and N. Pise, *Procedia. Comput. Sci.*, 2015, **48**, 735–740.
- 27 A. N. Hoshyar, A. Al-Jumaily and A. N. Hoshyar, *Procedia. Comput. Sci.*, 2014, 42, 25–31.
- 28 R. Sumithra, M. Suhil and D. Guru, *Procedia. Comput. Sci.*, 2015, **45**, 76–85.
- 29 P. Mehta and B. Shah, *Procedia. Comput. Sci.*, 2016, **85**, 309–316.

- 30 C. Lu, M. Mahmood, N. Jha and M. Mandal, *IEEE J. Biomed. Health Inform.*, 2013, 17, 284–296.
- 31 M. A. H. Bhuiyan, I. Azad and M. K. Uddin, *Int. J. Sci. Eng. Res.*, 2013, 4, 1–6.
- 32 S. Chatterjee, D. Dey and S. Munshi, Mathematical morphology aided shape, texture and colour feature extraction from skin lesion for identification of malignant melanoma, *International Conference on Condition Assessment Techniques in Electrical Systems (CATCON)*, 2013.
- 33 A. Pennisi, D. D. Bloisi, D. Nardi, A. R. Giampetruzzi, C. Mondino and A. Facchiano, *Comput. Med. Imag. Grap.*, 2016, 52, 89–103.
- 34 J. A. Jaleel, S. Salim and R. Aswin, Computer Aided Detection of Skin Cancer, *International Conference on Circuits, Power and Computing Technologies (ICCPCT)*, 2013.
- 35 M. Elbaum, Dermatol. Clin., 2002, 20, 735-747.
- 36 P. Schmid-Saugeona, J. Guillodb and J.-P. Thirana, *Comput. Med. Imag. Grap.*, 2003, 27, 65–78.
- 37 R. Garnavi, M. Aldeen and J. Bailey, *IEEE Trans. Inf. Technol. Biomed.*, 2012, **16**, 1239–1252.
- 38 C. Doukas, P. Stagkopoulos, C. T. Kiranoudis and I. Maglogiannis, Automated skin lesion assessment using mobile technologies and cloud platforms, *Annual International Conference of the IEEE Engineering in Medicine and Biology Society*, 2012.
- 39 A. Karargyris, O. Karargyris and A. Pantelopoulos, DERMA/ Care: An Advanced image-Processing Mobile Application for Monitoring Skin Cancer, *IEEE 24th International Conference on Tools with Artificial Intelligence*, 2012.
- 40 J. A. Wolf, J. F. Moreau, O. Akilov, T. Patton, J. C. English, J. Ho and L. K. Ferris, *JAMA Dermatol.*, 2013, 149, 422–426.
- 41 A. Masood and A. Ali Al-Jumaily, *Int. J. Biomed. Imaging*, 2013, 2013, 1-22.
- 42 A. Das, T. Swedish, A. Wahi, M. Moufarrej, M. Noland, T. Gurry, E. Aranda-Michel, D. Aksel, S. Wagh and V. Sadashivaiah, Mobile phone based mini-spectrometer for rapid screening of skin cancer, *Next-Generation Spectroscopic Technologies VIII*, 2015, Proceedings vol. 9482, 94820M.
- 43 P. Giri and K. Saravanakumar, *Oriental Journal of Computer Science and Technology*, 2017, **10**, 391–399.
- 44 R. R. Anderson, Arch. Dermatol., 1991, 127, 1000-1005.
- 45 S. W. Menzies, Dermatol. Ther., 2006, 19, 32-39.
- 46 J. Risser, Z. Pressley, E. Veledar, C. Washington and S. C. Chen, *J. Am. Acad. Dermatol.*, 2007, 57, 428–434.
- 47 G. Salerni, C. Carrera, L. Lovatto, R. M. Martí-Laborda, G. Isern, J. Palou, L. Alós, S. Puig and J. Malvehy, *J. Am. Acad. Dermatol.*, 2012, **67**, 836–845.
- 48 E. D. Drugge, E. R. Volpicelli, R. M. Sarac, S. R. Strang, D. M. Elston and R. J. Drugge, J. Am. Acad. Dermatol., 2018, 78, 182–183.
- 49 W. H. Green, S. Q. Wang and A. B. Cognetta, *Arch. Dermatol.*, 2009, 145, 910–915.
- 50 A. Steiner, H. Pehamberger and K. Wolff, *J. Am. Acad. Dermatol.*, 1987, **17**, 584–591.

- 51 H. Lorentzen, K. Weismann, C. S. Petersen, F. Grønhøj Larsen, L. Secher and V. Skødt, *Acta Derm.-Venereol.*, 1999, 79, 301–304.
- 52 G. Argenziano and H. P. Soyer, *Lancet Oncol.*, 2001, 2, 443–449.
- 53 A. Herschorn, Can. Fam. Physician, 2012, 58, 740-745.
- 54 M.-L. Bafounta, A. Beauchet, P. Aegerter and P. Saiag, *Arch. Dermatol.*, 2001, **137**, 1343–1350.
- 55 W. Stolz, R. Schiffner and W. H. Burgdorf, *Clin. Dermatol.*, 2002, **20**, 276–278.
- 56 H. P. Soyer, G. Argenziano, S. Chimenti and V. Ruocco, *Eur. J. Dermatol.*, 2001, **11**, 270–276.
- 57 G. Pagnanelli, H. Soyer, G. Argenziano, R. Talamini, R. Barbati, L. Bianchi, E. Campione, I. Carboni, A. Carrozzo and M. Chimenti, *Br. J. Dermatol.*, 2003, 148, 698–702.
- 58 G. Argenziano, I. Zalaudek, R. Corona, F. Sera, L. Cicale, G. Petrillo, E. Ruocco, R. Hofmann-Wellenhof and H. P. Soyer, *Arch. Dermatol.*, 2004, 140, 1485–1489.
- 59 R. P. Braun, H. S. Rabinovitz, M. Oliviero, A. W. Kopf and J.-H. Saurat, *J. Am. Acad. Dermatol.*, 2005, **52**, 109–121.
- 60 G. Argenziano, S. Puig, I. Zalaudek, F. Sera, R. Corona, M. Alsina, F. Barbato, C. Carrera, G. Ferrara and A. Guilabert, J. Clin. Oncol., 2006, 24, 1877–1882.
- 61 B. Erkol, R. H. Moss, R. Joe Stanley, W. V. Stoecker and E. Hvatum, *Skin. Res. Technol.*, 2005, **11**, 17–26.
- 62 M. Emre Celebi, Y. Alp Aslandogan, W. V. Stoecker, H. Iyatomi, H. Oka and X. Chen, *Skin. Res. Technol.*, 2007, 13, 454–462.
- 63 M. Emre Celebi, H. A. Kingravi, H. Iyatomi, Y. Alp Aslandogan, W. V. Stoecker, R. H. Moss, J. M. Malters, J. M. Grichnik, A. A. Marghoob and H. S. Rabinovitz, *Skin. Res. Technol.*, 2008, 14, 347–353.
- 64 M. Sadeghi, M. Razmara, T. K. Lee and M. S. Atkins, *Comput. Med. Imag. Grap.*, 2011, 35, 137–143.
- 65 Q. Abbas, M. E. Celebi, I. Fondón García and M. Rashid, *Skin. Res. Technol.*, 2011, 17, 91–100.
- 66 P. Rubegni, P. Sbano, M. Burroni, G. Cevenini, C. Bocchi, F. M. Severi, M. Risulo, F. Petraglia, G. Dell'Eva and M. Fimiani, *Skin. Res. Technol.*, 2007, 13, 143–147.
- 67 M. E. Celebi, H. Iyatomi, G. Schaefer and W. V. Stoecker, *Comput. Med. Imag. Grap.*, 2009, **33**, 148–153.
- 68 M. C. Fargnoli, D. Kostaki, A. Piccioni, T. Micantonio and K. Peris, *Eur. J. Dermatol.*, 2012, **22**, 456–463.
- 69 M. Sadeghi, T. K. Lee, D. McLean, H. Lui and M. S. Atkins, *IEEE Trans. Med. Imaging.*, 2013, **32**, 849–861.
- 70 A. Esteva, B. Kuprel, R. A. Novoa, J. Ko, S. M. Swetter, H. M. Blau and S. Thrun, *Nature*, 2017, 542, 115.
- 71 F. Kaliyadan, Indian Dermatol. Online. J., 2016, 7, 359.
- 72 A. Srivastava, B. Hughes, L. Hughes and J. Woodcock, *Br. J. Surg.*, 1986, 73, 790–792.
- 73 L. Serrone, F. Solivetti, M. Thorel, L. Eibenschutz, P. Donati and C. Catricala, *Melanoma Res.*, 2002, **12**, 287–290.
- 74 C. Harland, S. Kale, P. Jackson, P. Mortimer and J. Bamber, Br. J. Dermatol., 2000, 143, 281–289.
- 75 C. Speed, Rheumatology, 2001, 40, 1331-1336.
- 76 A. Taruttis and V. Ntziachristos, Nat. Photonics, 2015, 9, 219.

- 77 K. S. Valluru, K. E. Wilson and J. K. Willmann, *Radiology*, 2016, 280, 332–349.
- 78 M. Xu and L. V. Wang, Rev. Sci. Instrum., 2006, 77, 041101.
- 79 S. Mallidi, G. P. Luke and S. Emelianov, *Trends Biotechnol.*, 2011, 29, 213–221.
- 80 V. Ntziachristos and D. Razansky, Chem. Rev., 2010, 110, 2783–2794.
- 81 L. V. Wang and S. Hu, science, 2012, 335, 1458-1462.
- 82 S. Zackrisson, S. Van De Ven and S. Gambhir, *Cancer Res.*, 2014, 74, 979–1004.
- 83 D. Rallan and C. Harland, *Clin. Exp. Dermatol.*, 2003, 28, 632-638.
- 84 T. Cammarota, F. Pinto, A. Magliaro and A. Sarno, *Eur. J. Radiol.*, 1998, 27, S215–S223.
- 85 A. K. Gupta, D. H. Turnbull, F. S. Foster, K. A. Harasiewicz, D. T. Shum, R. Prussick, G. N. Watteel, L. N. Hurst and D. N. Sauder, *Dermatol. Surg.*, 1996, 22, 131–136.
- 86 S. El Gammal, C. El Gammal, K. Kaspar, C. Pieck, P. Altmeyer, M. Vogt and H. Ermert, *J. Invest. Dermatol.*, 1999, 113, 821–829.
- 87 B. Bessoud, N. Lassau, S. Koscielny, C. Longvert, M.-F. Avril, P. Duvillard, V. Rouffiac, J. Leclère and A. Roche, *Ultrasound Med. Biol.*, 2003, 29, 875–879.
- 88 D. Jasaitiene, S. Valiukeviciene, G. Linkeviciute, R. Raisutis, E. Jasiuniene and R. Kazys, *J. Eur. Acad. Dermatol. Venereol.*, 2011, 25, 375–382.
- 89 M.-H. Schmid-Wendtner and W. Burgdorf, *Arch. Dermatol.*, 2005, **141**, 217–224.
- 90 D. S. Rigel, J. Russak and R. Friedman, *Ca-Cancer J. Clin.*, 2010, **60**, 301–316.
- 91 X. Wortsman, Radiology Research and Practice, 2012, 2012, 814396.
- 92 D. DiGiacinto, J. Bagley and A. M. Goldsbury, *Journal of Diagnostic Medical Sonography*, 2016, 32, 140–146.
- 93 X. Wortsman, J. Ultrasound Med., 2012, 31, 97-111.
- 94 X. Wortsman, J. Ultrasound Med., 2013, 32, 567-572.
- 95 X. Wortsman, P. Vergara, A. Castro, D. Saavedra, F. Bobadilla, I. Sazunic, V. Zemelman and J. Wortsman, *J. Eur. Acad. Dermatol. Venereol.*, 2015, **29**, 702–707.
- 96 C. Voit, T. Mayer, T. M. Proebstle, L. Weber, M. Kron, M. Krupienski, U. Zeelen, W. Sterry and A. Schoengen, *Cancer Cytopathology*, 2000, 90, 186–193.
- 97 C. Voit, A. Schoengen, M. Schwürzer-Voit, L. Weber, J. Ulrich, W. Sterry and T. M. Proebstle, *Semin. Oncol.*, 2002, **29**(4), 353–360.
- 98 G. Schäfer-Hesterberg, A. Schoengen, W. Sterry and C. Voit, *Expert. Rev. Anticancer. Ther.*, 2007, 7, 1707–1716.
- 99 A. Blum, M.-H. Schmid-Wendtner, V. Mauss-Kiefer, J. Y. Eberle, C. Kuchelmeister and D. Dill-Müller, *Dermatology*, 2006, 212, 47–52.
- 100 A. Gerger, S. Koller, W. Weger, E. Richtig, H. Kerl, H. Samonigg, P. Krippl and J. Smolle, *Cancer*, 2006, 107, 193–200.
- 101 J. Malvehy and G. Pellacani, *Acta Derm.-Venereol.*, 2017, **97**, 22–30.
- 102 G. Pellacani, P. Pepe, A. Casari and C. Longo, Br. J. Dermatol., 2014, 171, 1044–1051.

103 G. Pellacani, A. M. Cesinaro and S. Seidenari, *Modern pathology*, 2005, **18**, 469.

- 104 H. Y. Kang, P. Bahadoran, I. Suzuki, D. Zugaj, A. Khemis, T. Passeron, P. Andres and J. P. Ortonne, *Experimental dermatology*, 2010, **19**, e228–e233.
- 105 N. Brahimi and P. Guitera, in *Pigmentary Skin Disorders*, Springer, 2018, pp. 93–106.
- 106 H. Zeng, Z. Wu, Y. Tian, H. Wang, A. Lee, J. Zhao, S. Tang, D. McLean, S. Kalia and H. Lui, Microscopy Histopathology and Analytics, in *Proceedings Biophotonics Congress: Biomedical Optics Congress 2018 (Microscopy/Translational/Brain/OTS), Part of OSA Biophotonics Congress: Biomedical Optics*, Hollywood, Florida, United States, 3–6 April 2018.
- 107 V. Ahlgrimm-Siess, M. Laimer, H. S. Rabinovitz, M. Oliviero, R. Hofmann-Wellenhof, A. A. Marghoob and A. Scope, *Current Dermatology Reports*, 2018, 7(2), 105–118.
- 108 N. Iftimia, W. R. Brugge and D. X. Hammer, *Advances in Optical Imaging for Clinical Medicine*, John Wiley & Sons, 2011.
- 109 A. N. Yaroslavsky, J. G. Barbosa, V. Neel, C. A. DiMarzio and R. R. Anderson, *J. Biomed. Opt.*, 2005, **10**, 014011.
- 110 S. K. T. Que, J. M. Grant-Kels, H. S. Rabinovitz, M. Oliviero and A. Scope, *Dermatol. Clin.*, 2016, 34, 469–475.
- 111 Confocal microscopyhttps://www.jic.ac.uk/microscopy/more/T5\_8.htm, (accessed 28/03/2018, 2018).
- 112 M. Rajadhyaksha, A. Marghoob, A. Rossi, A. C. Halpern and K. S. Nehal, *Lasers Surg. Med.*, 2017, **49**, 7–19.
- 113 E. Flores, O. Yelamos, M. Cordova, K. Kose, W. Phillips, A. Rossi, K. Nehal and M. Rajadhyaksha, 2017.
- 114 F. Ferrari, S. Bassoli, G. Pellacani, G. Argenziano, A. M. Cesinaro and C. Longo, *Dermatology*, 2017, 233.
- 115 C. Chiaverini, F. Le Duff, A. Deville, N. Cardot-Leccia, J. Lacour and P. Bahadoran, *Br. J. Dermatol.*, 2018.
- 116 H. Lui, J. Zhao, D. McLean and H. Zeng, *Cancer Res.*, 2012, 72, 2491–2500.
- 117 I. A. Bratchenko, V. P. Sherendak, O. O. Myakinin, D. N. Artemyev, A. A. Moryatov, E. Borisova, L. Avramov, L. A. Zherdeva, A. E. Orlov and S. V. Kozlov, *J. Biomed. Photonics. Eng.*, 2018, 010301.
- 118 E. Borisova, T. Genova-Hristova, P. Troyanova, E. Pavlova, I. Terziev, O. Semyachkina-Glushkovskaya, M. Lomova, E. Genina, G. Stanciu and D. Tranca, Multispectral detection of cutaneous lesions using spectroscopy and microscopy approaches, Photonics in Dermatology and Plastic Surgery 2018, SPIE BiOS, San Francisco, California, United States, 2018, Proceedings vol. 10467, 104670M, DOI: 10.1117/12.2289119.
- 119 S. Sigurdsson, P. A. Philipsen, L. K. Hansen, J. Larsen, M. Gniadecka and H.-C. Wulf, *IEEE Trans. Biomed. Eng.*, 2004, 51, 1784–1793.
- 120 M. Gniadecka, H. C. Wulf, O. F. Nielsen, D. H. Christensen and J. Hercogova, *Photochem. Photobiol.*, 1997, **66**, 418–423.
- 121 M. Gniadecka, H. Wulf, N. N. Mortensen, O. F. Nielsen and D. H. Christensen, *J. Raman Spectrosc.*, 1997, **28**, 125–129.
- 122 B. Schrader, B. Dippel, S. Fendel, S. Keller, T. Löchte, M. Riedl, R. Schulte and E. Tatsch, *J. Mol. Struct.*, 1997, 408, 23–31.

- 123 S. Fendel and B. Schrader, *Fresenius' J. Anal. Chem.*, 1998, 360, 609–613.
- 124 A. A. Martin, R. A. B. Carter, L. de Oliveira Nunes, E. A. L. Arisawa and L. Silveira, Principal components analysis of FT-Raman spectra of *ex vivo* basal cell carcinoma, Biomedical Vibrational Spectroscopy and Biohazard Detection Technologies, Biomedical Optics 2004, San Jose, CA, United States, 2004, Proceedings vol. 5321, DOI: 10.1117/12.528239.
- 125 J. Zhao, H. Lui, D. I. McLean and H. Zeng, Real-time raman spectroscopy for non-invasive skin cancer detection preliminary results, 30th Annual International Conference of the IEEE Engineering in Medicine and Biology Society, 2008.
- 126 C. A. Lieber, S. K. Majumder, D. L. Ellis, D. D. Billheimer and A. Mahadevan-Jansen, *Lasers Surg. Med.*, 2008, **40**, 461–467.
- 127 L. Silveira, F. L. Silveira, R. A. Zângaro, M. T. Pacheco and B. Bodanese, *J. Biomed. Opt.*, 2012, **17**, 077003.
- 128 D. J. Carpenter, M. B. Sajisevi, N. Chapurin, C. S. Brown, T. Cheng, G. M. Palmer, D. S. Stevenson, C. L. Rao, R. P. Hall and C. R. Woodard, *Lasers Surg. Med.*, 2018, 1–7.
- 129 J. Sandby-Møller, T. Poulsen and H. C. Wulf, *Photochem. Photobiol.*, 2003, 77, 616–620.
- 130 J. Sandby-Møller, E. Thieden, P. Philipsen, J. Heydenreich and H. Wulf, *Photodermatol., Photoimmunol. Photomed.*, 2004, **20**, 33–40.
- 131 I. Bratchenko, Y. A. Kristoforova, O. Myakinin, D. Artemyev, S. Kozlov, A. Moryatov and V. Zakharov, Fluorescence spectroscopy for neoplasms control, Biophotonics: Photonic Solutions for Better Health Care V, SPIE Photonics Europe, Brussels, Belgium, 2016, Proceedings vol. 9887, 98870Y, DOI: 10.1117/12.2227610.
- 132 E. Borisova, A. Zhelyazkova, T. Genova, P. Troyanova, E. Pavlova, N. Penkov and L. Avramov, Autofluorescence spectroscopy techniques for skin cancer diagnostics, 2016 International Conference Laser Optics (LO), IEEE, St. Petersburg, Russia, 2016.
- 133 R. R. Alfano, B. Das and G. Tang, Method and apparatus for distinguishing cancerous tissue from benign tumor tissue, benign tissue or normal tissue using native fluorescence, US5131398A, 1992.
- 134 S. G. Vari and W. S. Grundfest, Method for determining the biodistribution of substances using fluorescence spectroscopy, US5377676A, 1995.
- 135 H. Sterenborg, M. Motamedi, R. Wagner, M. Duvic, S. Thomsen and S. Jacques, *Lasers. Med. Sci.*, 1994, 9, 191–201.
- 136 W.-H. Boehncke, K. König, R. Kaufmann, W. Scheffold, O. Prümmer and W. Sterry, *Arch. Dermatol. Res.*, 1994, 286, 300–303.
- 137 S. G. Vari, T. Papazoglou and W. S. Grundfest, Apparatus and method of use for a photosensitizer enhanced fluorescence based biopsy needle, US5318023A, 1994.
- 138 T. Vo-Dinh, M. Panjehpour and B. F. Overholt, Laser-induced differential normalized fluorescence method for cancer diagnosis, US5579773A, 1996.

139 L. Brancaleon, A. J. Durkin, J. H. Tu, G. Menaker, J. D. Fallon and N. Kollias, *Photochem. Photobiol.*, 2001, 73, 178–183.

**RSC Advances** 

- 140 A. Yaroslavsky, V. Neel and R. Anderson, Opt. Lett., 2004, 29, 2010–2012.
- 141 P. De Beule, C. Dunsby, N. Galletly, G. Stamp, A. Chu, U. Anand, P. Anand, C. Benham, A. Naylor and P. French, *Rev. Sci. Instrum.*, 2007, 78, 123101.
- 142 S. Wang, J. Zhao, H. Lui, Q. He and H. Zeng, *Skin. Res. Technol.*, 2013, **19**, 20–26.
- 143 K. Kong, C. J. Rowlands, S. Varma, W. Perkins, I. H. Leach, A. A. Koloydenko, H. C. Williams and I. Notingher, *Proc. Natl. Acad. Sci.*, 2013, 110, 15189–15194.
- 144 X. Zhang, A. Fales and T. Vo-Dinh, Sensors, 2015, 15, 21746– 21759.
- 145 C. de Paula Campos, D. A. Camila de Paula, M. S. Nogueira, L. T. Moriyama, S. Pratavieira and C. Kurachi, *Photodiagn. Photodyn. Ther.*, 2017, 20, 21–27.
- 146 R. Woodward, V. Wallace, D. Arnone, E. Linfield and M. Pepper, *J. Biol. Phys.*, 2003, **29**, 257–259.
- 147 K. I. Zaytsev, K. G. Kudrin, I. V. Reshetov, A. A. Gavdush, N. V. Chernomyrdin, V. E. Karasik and S. O. Yurchenko, J. Phys.: Conf. Ser., 2015, 584, 012023.
- 148 M. Ney and I. Abdulhalim, J. Biomed. Opt., 2015, 20, 125007.
- 149 I. Kašalynas, R. Venckevičius, L. Minkevičius, A. Sešek,
  F. Wahaia, V. Tamošiūnas, B. Voisiat, D. Seliuta,
  G. Valušis and A. Švigelj, Sensors, 2016, 16, 432.
- 150 S.-G. Park, K. H. Jin, M. Yi, J. C. Ye, J. Ahn and K.-H. Jeong, ACS Nano, 2012, 6, 2026–2031.
- 151 N. T. Yardimci, S. Cakmakyapan, S. Hemmati and M. Jarrahi, *Sci. Rep.*, 2017, 7, 4166.
- 152 K. Moldosanov, A. Postnikov, V. Lelevkin and N. Kairyev, *Ferroelectrics*, 2017, **509**, 158–166.
- 153 C. S. Joseph, A. N. Yaroslavsky, V. A. Neel, T. M. Goyette and R. H. Giles, *Lasers Surg. Med.*, 2011, **43**, 457–462.
- 154 X. Yang, X. Zhao, K. Yang, Y. Liu, Y. Liu, W. Fu and Y. Luo, *Trends Biotechnol.*, 2016, **34**, 810–824.
- 155 M. Shur, Fundamental & Applied Problems of Terahertz Devices and Technologies: Selected Papers from the Russia-Japan-USA Symposium (RJUS TeraTech-2014) 17–21 June 2014, New York, USA, World Scientific, 2015.
- 156 M. R. Grootendorst, A. J. Fitzgerald, S. G. B. de Koning, A. Santaolalla, A. Portieri, M. Van Hemelrijck, M. R. Young, J. Owen, M. Cariati and M. Pepper, *Biomed. Opt. Express*, 2017, 8, 2932–2945.
- 157 R. I. Stantchev, D. B. Phillips, P. Hobson, S. M. Hornett, M. J. Padgett and E. Hendry, *Optica*, 2017, 4, 989–992.
- 158 J. M. Schmitt, *IEEE J. Sel. Top. Quantum Electron.*, 1999, 5, 1205–1215.
- 159 M. Ibne Mokbul, J. Med. Eng., 2017, 2017, 1-20.
- 160 R. Wessels, D. De Bruin, D. Faber, T. Van Leeuwen, M. Van Beurden and T. J. Ruers, *Lasers Med. Sci.*, 2014, **29**, 1297–1305
- 161 M. R. Hee, E. A. Swanson, J. A. Izatt, J. M. Jacobson and J. G. Fujimoto, *Opt. Lett.*, 1993, **18**, 950–952.
- 162 A. M. Sergeev, V. M. Gelikonov, G. V. Gelikonov, F. I. Feldchtein, K. I. Pravdenko, D. V. Shabanov,

- N. D. Gladkova, V. Pochinko, V. Zhegalov and G. Dmitriev, *In vivo* optical coherence tomography of human skin microstructure, Biomedical Optoelectronic Devices and Systems II, International Symposium on Biomedical Optics Europe '94, Lille, France, 1994, Proceedings vol. 2328, DOI: 10.1117/12.197520.
- 163 H. Brunner, J. Strohm, M. Hassel and R. W. Steiner, Optical coherence tomography (OCT) of human skin with a slowscan CCD camera, Photon Propagation in Tissues, Barcelona, Spain, BiOS Europe '95, 1995, Proceedings vol. 2626, DOI: 10.1117/12.228675.
- 164 J. Welzel, E. Lankenau, R. Birngruber and R. Engelhardt, *J. Am. Acad. Dermatol.*, 1997, 37, 958–963.
- 165 Y. Pan and D. L. Farkas, J. Biomed. Opt., 1998, 3, 446-456.
- 166 Y. Zhao, Z. Chen, C. Saxer, S. Xiang, J. F. de Boer and J. S. Nelson, *Opt. Lett.*, 2000, 25, 114–116.
- 167 J. Welzel, Skin. Res. Technol., 2001, 7, 1-9.
- 168 M. C. Pierce, J. Strasswimmer, H. Park, B. Cense and J. F. de Boer, *J. Biomed. Opt.*, 2004, **9**, 287–292.
- 169 A. Alex, J. Weingast, M. Weinigel, M. Kellner-Höfer, R. Nemecek, M. Binder, H. Pehamberger, K. König and W. Drexler, J. Biophotonics, 2013, 6, 352–362.
- 170 M. A. Calin, S. V. Parasca, R. Savastru, M. R. Calin and S. Dontu, *J. Cancer Res. Clin. Oncol.*, 2013, **139**, 1083–1104.
- 171 Y. Su, X. S. Yao, Z. Li, Z. Meng, T. Liu and L. Wang, *Biomed. Opt. Express*, 2015, **6**, 500–513.
- 172 D. Yücel, L. Themstrup, M. Manfredi and G. Jemec, *Skin. Res. Technol.*, 2016, 22, 497–504.
- 173 N. De Carvalho, S. Schuh, N. Kindermann, R. Kästle, J. Holmes and J. Welzel, Skin. Res. Technol., 2018, 24, 145–151.
- 174 M. Ahlström, L. Gjerdrum, H. Larsen, C. Fuchs, A. Sørensen, J. Forman, M. Ågren and M. Mogensen, *Skin. Res. Technol.*, 2018, 24, 65–72.
- 175 A. Varkentin, M. Mazurenka, E. Blumenröther, L. Behrendt, S. Emmert, U. Morgner, M. Meinhardt-Wollweber, M. Rahlves and B. Roth, J. Biophotonics, 2018, e201700288.
- 176 N. Iftimia, O. Yélamos, C.-S. J. Chen, G. Maguluri, M. A. Cordova, A. Sahu, J. Park, W. Fox, C. Alessi-Fox and M. Rajadhyaksha, *J. Biomed. Opt.*, 2017, **22**, 076006.
- 177 D. Kapsokalyvas, N. Bruscino, D. Alfieri, V. de Giorgi, G. Cannarozzo, R. Cicchi, D. Massi, N. Pimpinelli and F. S. Pavone, *Opt. Express*, 2013, 21, 4826–4840.
- 178 R. M. Levenson and J. R. Mansfield, *Cytometry, Part A*, 2006, **69**, 748–758.
- 179 J. Mansfield, Vet. Pathol., 2014, 51, 185-210.
- 180 N. A. Hagen and M. W. Kudenov, *Opt. Eng.*, 2013, **52**, 090901.
- 181 D. Gutkowicz-Krusin, M. Elbaum, M. Greenebaum, A. Jacobs and A. Bogdan, Systems and methods for the multispectral imaging and characterization of skin tissue, US6081612A, 2000.
- 182 J. Zhang, C.-I. Chang, S. J. Miller and K. A. Kang, *Biomed. Instrum. Technol.*, 2000, **34**, 275–282.
- 183 S. Tomatis, M. Carrara, A. Bono, C. Bartoli, M. Lualdi, G. Tragni, A. Colombo and R. Marchesini, *Phys. Med. Biol.*, 2005, 50, 1675.

184 M. Carrara, S. Tomatis, A. Bono, C. Bartoli, D. Moglia, M. Lualdi, A. Colombo, M. Santinami and R. Marchesini, *Phys. Med. Biol.*, 2005, **50**, N345.

- 185 A. P. Dhawan, Method and apparatus for multi-spectral imaging and analysis of skin lesions and biological tissues, US9572494B2, 2017.
- 186 A. P. Dhawan, B. D'Alessandro, S. Patwardhan and N. Mullani, Multispectral Optical Imaging of Skin-Lesions for Detection of Malignant Melanomas, *Annual International Conference of the IEEE Engineering in Medicine and Biology Society 2009*, Minneapolis, Minnesota, USA, September 2–6, 2009, DOI: 10.1109/IEMBS.2009.5334045.
- 187 I. Diebele, I. Kuzmina, J. Kapostinsh, A. Derjabo and J. Spigulis, Melanoma-nevus differentiation by multispectral imaging, *European Conference on Biomedical Optics 2011*, Munich, Germany, 22–26 May 2011, ISBN: 9780819486844, DOI: 10.1364/ECBO.2011.80872G.
- 188 I. Kuzmina, I. Diebele, L. Valeine, D. Jakovels, A. Kempele, J. Kapostinsh and J. Spigulis, Multi-spectral imaging analysis of pigmented and vascular skin lesions: results of a clinical trial, Photonic Therapeutics and Diagnostics VII, SPIE BiOS, San Francisco, California, United States, 2011, Proceedings vol. 7883, 788312, DOI: 10.1117/12.887207.
- 189 I. Diebele, A. Bekina, A. Derjabo, J. Kapostinsh, I. Kuzmina and J. Spigulis, Analysis of skin basalioma and melanoma by multispectral imaging, Biophotonics: Photonic Solutions for Better Health Care III, SPIE Photonics Europe, Brussels, Belgium, 2012, Proceedings vol. 8427, 842732, DOI: 10.1117/12.922301.
- 190 D. S. Rigel, M. Roy, J. Yoo, C. J. Cockerell, J. K. Robinson and R. White, *Arch. Dermatol.*, 2012, **148**, 541–543.
- 191 H. K. Kim, N. Tucker, F. Debernardis and A. H. Hielscher, Melanoma Detection and Characterization with a 6layered multispectral model, *Optics and the Brain 2016*, Fort Lauderdale, Florida, United States, 2016, ISBN: 978-1-943580-10-1, DOI: 10.1364/CANCER.2016.JTu3A.26.
- 192 X. Delpueyo, M. Vilaseca, S. Royo, M. Ares, L. Rey,
  F. Sanabria, S. Puig, G. Pellacani, F. N. Lavedán and
  G. Solomita, Multidisciplinary Digital Publishing
  Institute, *Proceedings*, 2017, 1, 701.
- 193 M. Sharma, E. Marple, J. Reichenberg and J. W. Tunnell, *Rev. Sci. Instrum.*, 2014, **85**, 083101.
- 194 M. F. Modest, Radiative heat transfer, Academic press, 2013.
- 195 G. Gaussorgues and S. Chomet, *Infrared thermography*, Springer Science & Business Media, 2012.
- 196 A. Fitzgerald and J. Berentson-Shaw, *N. Z. Med. J.*, 2012, **125**, 80–91.
- 197 B. Lahiri, S. Bagavathiappan, T. Jayakumar and J. Philip, *Infrared Phys. Technol.*, 2012, 55, 221–235.
- 198 C. Herman, Expert Rev. Dermatol., 2013, 8, 177-184.
- 199 O. K. Cho and B. Holzgreve, Process and device for detecting the exchange of heat between the human body and the invented device and its correlation to the glucose concentration in human blood, US5924996A, 1999.

- 200 K. Goudjil, Skin cancer detection using non-invasive techniques: a review, US5581090A, 1996.
- 201 B. Bohunicky and S. A. Mousa, Nanotechnol., Sci. Appl., 2011, 4, 1.
- 202 The sKan: a low-cost skin cancer detection device engineered to end misdiagnosis, https://medium.com/dyson/the-skan-a-low-cost-skin-cancer-detection-device-engineered-to-end-misdiagnosis-c9a6beff3546, (accessed 05/03/2018), 2018.
- 203 N. Kambhatla, D. Kanevsky, W. W. Zadrozny and A. Zlatsin, Medical non-intrusive prevention based on network of embedded systems, US6238337B1, 2001.
- 204 V. Gruev, R. Perkins and T. York, Opt. Express, 2010, 18, 19087–19094.
- 205 J. Fraden, Active infrared motion detector and method for detecting movement, US4896039A, 1990.
- 206 E. Frei and M. Moshitzky, Apparatus for detection of tumors in tissue, US5143079A, 1992.
- 207 G. J. O'hara, J. J. Korff and P. A. Crill, Body temperature thermometer and method fo measuring human body temperature utilizing calibration mapping, US5293877A, 1994.
- 208 E. Ring and K. Ammer, Physio.l Meas., 2012, 33, R33.
- 209 A. L. Shada, L. T. Dengel, G. R. Petroni, M. E. Smolkin, S. Acton and C. L. Slingluff, *J. Surg. Res.*, 2013, **182**, e9–e14.
- 210 M. Bonmarin and F.-A. Le Gal, *Comput. Biol. Med.*, 2014, 47, 36–43.
- 211 A. M. N. Moustafa, H. H. Muhammed and M. Hassan, *Engineering*, 2013, 5, 18.
- 212 F. Huber, H. P. Lang, J. Zhang, D. Rimoldi and C. Gerber, *Swiss Med. Wkly.*, 2015, **145**, w14092.
- 213 V. Fioravanti, L. Brandhoff, S. van den Driesche, H. Breiteneder, M. Kitzwögerer, C. Hafner and M. J. Vellekoop, *Sensors*, 2016, 16, 1659.
- 214 T. Morimoto, S. Kimura, Y. Konishi, K. Komaki, T. Uyama, Y. Monden, D. Y. Kinouchi and D. T. Iritani, *J. Invest. Surg.*, 1993, **6**, 25–32.
- 215 N. Mitsuyama, T. Morimoto, Y. Kinouchi, T. Iritani, T. Sumi, S. Kimura and Y. Monden, *Nihon Geka Gakkai zasshi*, 1988, 89, 251–255.
- 216 B. H. Brown, J. Med. Eng. Technol., 2003, 27, 97-108.
- 217 D. G. Beetner, S. Kapoor, S. Manjunath, X. Zhou and W. V. Stoecker, *IEEE Trans. Biomed. Eng.*, 2003, **50**, 1020–1025.
- 218 P. Åberg, *Skin cancer as seen by electrical impedance*, Institutionen för laboratoriemedicin/Department of Laboratory Medicine, 2004.
- 219 Y. A. Glickman, O. Filo, M. David, A. Yayon, M. Topaz, B. Zamir, A. Ginzburg, D. Rozenman and G. Kenan, *Skin. Res. Technol.*, 2003, 9, 262–268.
- 220 P. Aberg, I. Nicander, J. Hansson, P. Geladi, U. Holmgren and S. Ollmar, *IEEE Trans. Biomed. Eng.*, 2004, **51**, 2097–2102.
- 221 P. Åberg, U. Birgersson, P. Elsner, P. Mohr and S. Ollmar, *Exp. Dermatol.*, 2011, **20**, 648–652.
- 222 P. Åberg, P. Geladi, I. Nicander, J. Hansson, U. Holmgren and S. Ollmar, *Skin. Res. Technol.*, 2005, 11, 281–286.

- 223 S. Hong, K. Lee, U. Ha, H. Kim, Y. Lee, Y. Kim and H.-J. Yoo, IEEE J. Solid-State Circuits, 2015, 50, 245-257.
- 224 R. P. Braun, J. Mangana, S. Goldinger, L. French, R. Dummer and A. A. Marghoob, Dermatol. Clin., 2017, 35, 489-493.
- 225 P. Mohr, U. Birgersson, C. Berking, C. Henderson, U. Trefzer, L. Kemeny, C. Sunderkötter, T. Dirschka, R. Motley and M. Frohm-Nilsson, Skin. Res. Technol., 2013, 19, 75-83.
- 226 Y. Yang, J. Wang, G. Yu, F. Niu and P. He, Physiol. Meas., 2006, 27, 1293.
- 227 N. M. Zain and K. K. Chelliah, Asian Pac. J. Cancer Prev., 2014, 15, 1327-1331.
- 228 J. Lademann, U. Jacobi, C. Surber, H.-J. Weigmann and J. Fluhr, Eur. J. Pharm. Biopharm., 2009, 72, 317-323.
- 229 W. Wachsman, V. Morhenn, T. Palmer, L. Walls, T. Hata, J. Zalla, R. Scheinberg, H. Sofen, S. Mraz and K. Gross, Br. J. Dermatol., 2011, 164, 797-806.
- 230 J. K. Patel, S. Konda, O. A. Perez, S. Amini, G. Elgart and B. Berman, Eur. J. Dermatol., 2008, 18, 617-631.
- 231 K. Rehman and M. H. Zulfakar, Pharm. Res., 2017, 34, 36-
- 232 F. S. G. Praça, W. S. G. Medina, J. O. Eloy, R. Petrilli, P. M. Campos, A. Ascenso and M. V. L. Bentley, Eur. J. Pharm. Sci., 2018, 111, 121-132.
- 233 S. Paliwal, B. H. Hwang, K. Y. Tsai and S. Mitragotri, Eur. J. Pharm. Sci., 2013, 50, 546-556.
- 234 C. Wassef and B. K. Rao, Int. J. Dermatol., 2013, 52, 1481-
- 235 W. Wachsman, M. Zapala, D. Udall, A. Paik, T. Hata, L. Walls, R. Wong, N. Schork and S. Chang, Training, 2007, 100, 100.
- 236 T. Vogt, Method for detection of melanoma, US7297480B2, 2007.

- 237 P. Berardi and F. Arcangeli, Melanoma Res., 1992, 2, 93-99. 238 N. Lee, A. Scope and H. Rabinovitz, Dermatol. Clin., 2017, 35, 521-524.
- 239 W. Denk, J. Biomed. Opt., 1996, 1, 296-305.
- 240 A. Ustione and D. Piston, J. Microsc., 2011, 243, 221-226.
- 241 K. König, T. Becker, P. Fischer, I. Riemann and K.-J. Halbhuber, Opt. Lett., 1999, 24, 113-115.
- 242 B. R. Masters, P. So and E. Gratton, Biophys. J., 1997, 72, 2405-2412.
- 243 B. R. Masters and P. T. So, Opt. Express, 2001, 8, 2-10.
- 244 E. B. Brown, R. B. Campbell, Y. Tsuzuki, L. Xu, P. Carmeliet, D. Fukumura and R. K. Jain, Nat. Med., 2001, 7, 864.
- 245 T. P. Padera, B. R. Stoll, P. T. So and R. K. Jain, Mol. Imaging, 2002, 1, 15353500200200004.
- 246 M. J. Koehler, K. König, P. Elsner, R. Bückle and M. Kaatz, Opt. Lett., 2006, 31, 2879-2881.
- 247 M. J. Koehler, S. Hahn, A. Preller, P. Elsner, M. Ziemer, A. Bauer, K. König, R. Bückle, J. W. Fluhr and M. Kaatz, Exp. Dermatol., 2008, 17, 519-523.
- 248 J. Paoli, M. Smedh, A.-M. Wennberg and M. B. Ericson, J. Invest. Dermatol., 2008, 128, 1248-1255.
- 249 E. Dimitrow, M. Ziemer, M. J. Koehler, J. Norgauer, K. König, P. Elsner and M. Kaatz, J. Invest. Dermatol., 2009, 129, 1752-1758.
- 250 M. J. Koehler, M. Speicher, S. Lange-Asschenfeldt, E. Stockfleth, S. Metz, P. Elsner, M. Kaatz and K. König, Exp. Dermatol., 2011, 20, 589-594.
- 251 S. Guo, S. Pfeifenbring, T. Meyer, G. Ernst, F. Eggeling, V. Maio, D. Massi, R. Cicchi, F. S. Pavone and J. Popp, J. Chemom., 2018, 32, e2963.
- 252 J. Paoli, M. Smedh and M. B. Ericson, Semin. Cutaneous Med. Surg., 2009, 28(3), 190-195.